



GRADIA[®] PLUS from GC

Modular composite system
for indirect restorations

Case Presentations



TABLE OF CONTENTS

Case presentations

IMPLANT SUPPORTED HYBRID RESTORATION WITH THIMBLE CROWNS by Bill Marais, USA	p. 3
TEMPORARY RESTORATIONS WITH GC GRADIA® PLUS by Stephen Lusty, UK	p. 9
CLINICAL STEP-BY-STEP WITH GC GRADIA® PLUS COMPOSITE, LUTED WITH G-CEM LINKFORCE™ by Dr. Rafał Mędzin, Poland	p. 14
FIRST IMPRESSIONS by Mark Bladen, UK	p. 19
RESTORATIONS WITH COMPOSITE IN CERAMIC REHABILITATION by Francisco Troyano, Spain	p. 26

The clinical cases presented hereafter will give you a good idea of how easy it is to get a convincing aesthetic result with minimum effort, and highlight the excellent features of this light-cured composite for indirect techniques. Before using the material, please carefully read the instructions for use.

IMPLANT SUPPORTED HYBRID RESTORATION WITH THIMBLE CROWNS

BY BILL MARAIS, USA



Bill Marais

Born in Johannesburg, South Africa, Bill moved to Cape Town at the start of his high school years. In 1993, he graduated as a Registered Dental Technician, after 4 years of study in Dental Technology (recognized Bachelors Degree in Prosthetic Sciences in the USA), from Cape Peninsula University of Technology. After working in a dental lab in South Africa for 3 years, Bill immigrated to the USA in 1996. In 1999, Bill opened his own lab, Disa Dental Studio, in Santa Monica, California. Bill moved his family and Disa Dental Studio to Portland, Oregon, in January 2011. Disa Dental Studio is a one-man lab focusing on high-end, complex, combination cases.

This case presentation describes the step by step manufacturing of an implant supported hybrid bridge using the thimble crown technique. On a PEKK framework multiple GC Initial LiSi Press copings will cemented and GC GRADIA® PLUS Gum will be used for gingiva reproduction.

Framework preparation



Sandblast framework with Al₂O₃ (50µm, 0.2MPa)



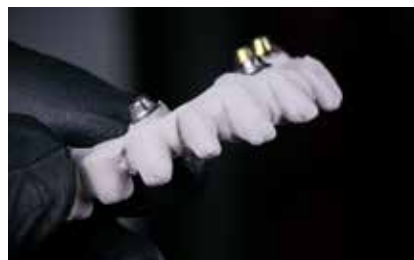

In order to avoid contamination it is advisable to wear rubber gloves. Steam clean and air dry.



Easy mixture of O-Base with OA (cfr. Opaque Mixing Ratio)



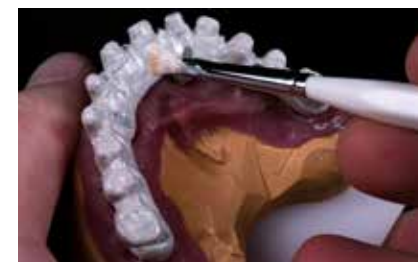

Application of a thin wash opaque layer. Light-cure.



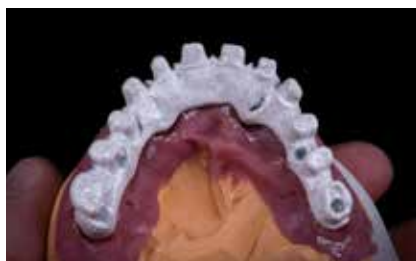

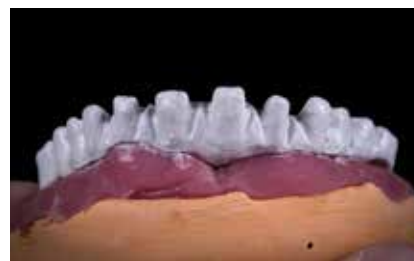

Application of a second opaque layer. Light-cure. Proceed until the complete framework is masked.

Etching process



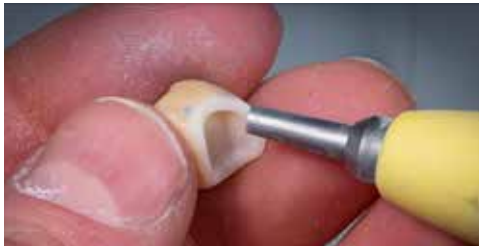

Sandblast LiSi Press units with Al_2O_3 (50 μ m, 0.2MPa) to remove all possible contaminations.



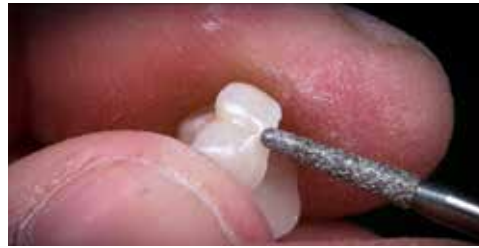

Remove glaze layer on the edges of the LiSi Press units to optimize etching procedure in a later stage.



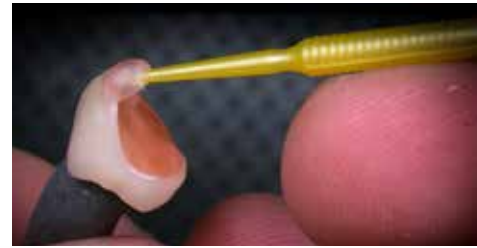

Apply hydrofluoric acid gel (5-9%) for 60 seconds to the inner surfaces of the restoration. Clean with water.



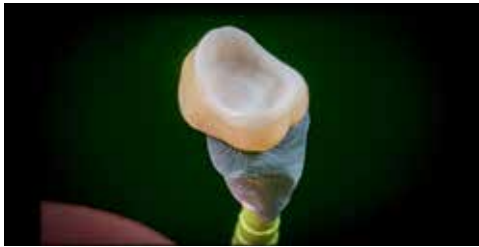

Result of acid etch on LiSi Press units.



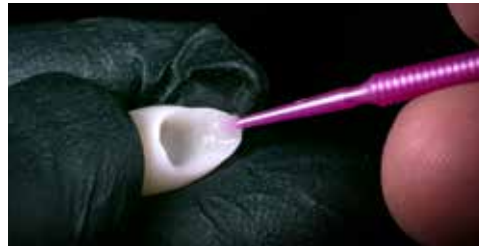

Apply CERAMIC PRIMER II or G-Multi PRIMER and allow to dry.



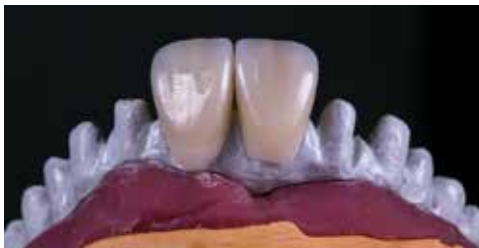

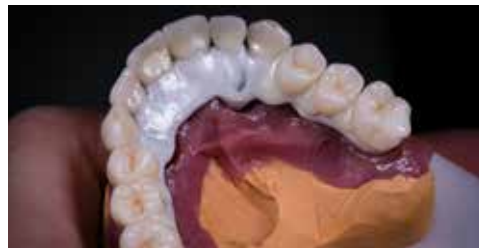

Cementing of LiSi Press units using G-CEM LinkForce™.



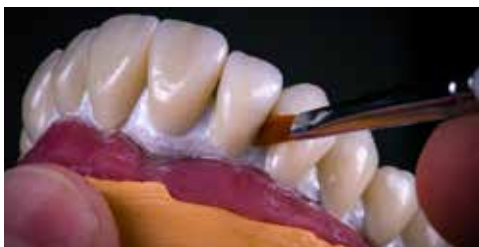

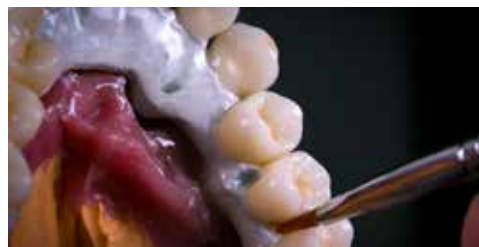

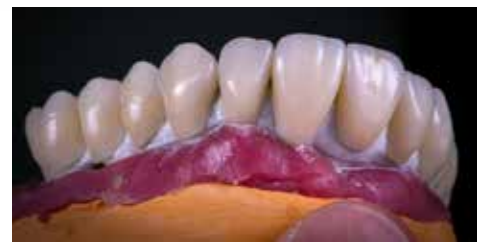

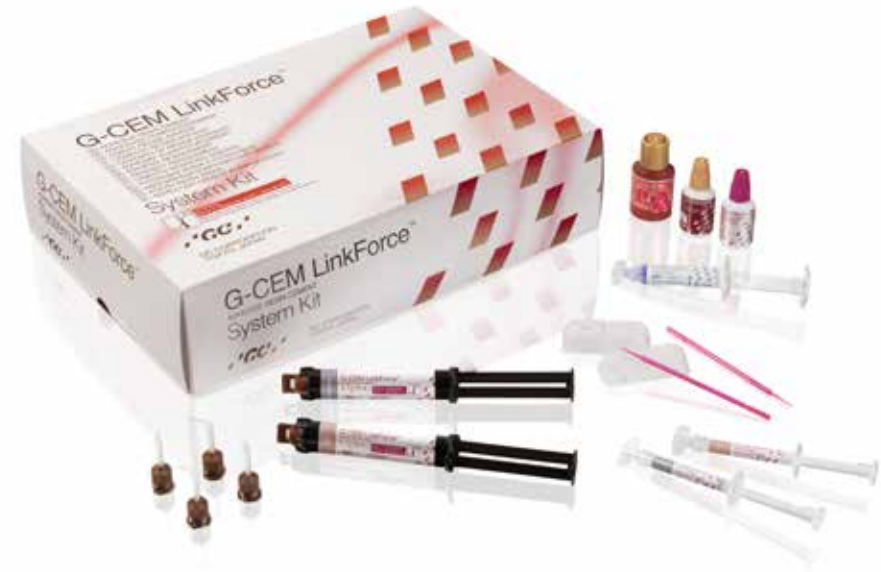

Removal and cleaning of G-CEM LinkForce™ access. Please make sure you thoroughly clean approximal spaces.

Step 1 – Bone tissue simulation



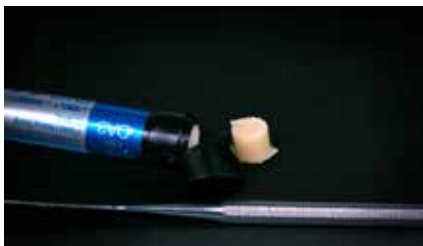

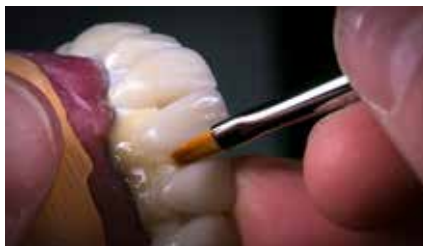

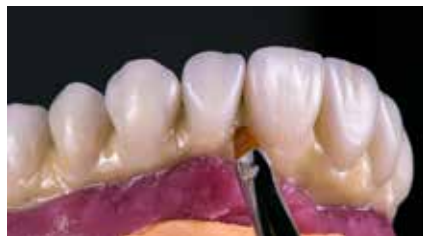

Application of GC GRADIA® PLUS Heavy Body Dentin A3 to simulate the bone structure.



Light-cure.

Step 2 – Application of different GC GRADIA® PLUS Gum Shades



Selection of different heavy body gum shades.



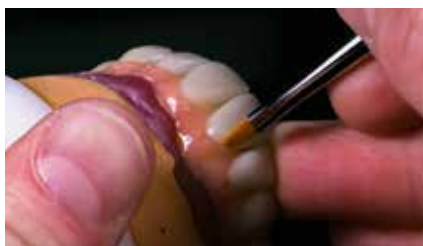

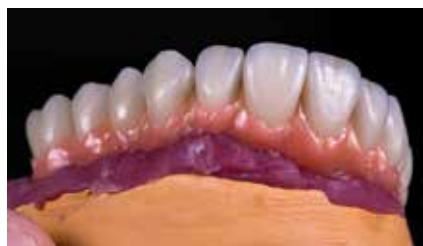

Application of GC GRADIA® PLUS Heavy Body Gum GHB-2.
Goal is to achieve with this step 95% of the final shape & texture.
Do not work with an extreme light source to avoid a pre-curing of the gum base material.

Step 3 – Characterization of the gum base material



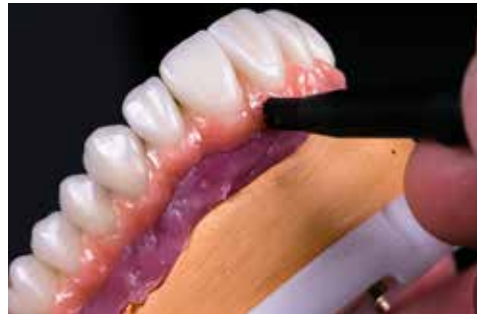

Next step is characterization with GC GRADIA® PLUS Lustré Paint into and onto the gum paste material.

Push the GLP-Bright red into the soft gum base material with a hard brush.



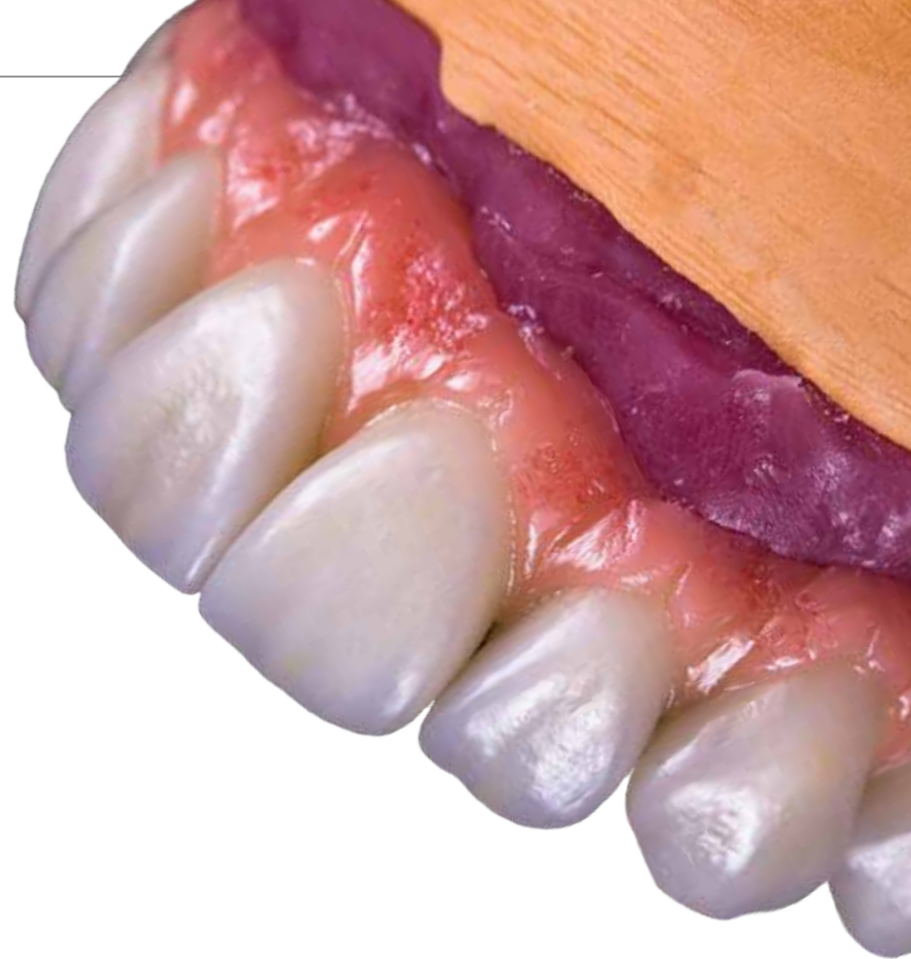

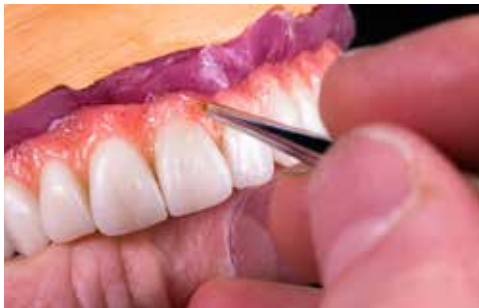

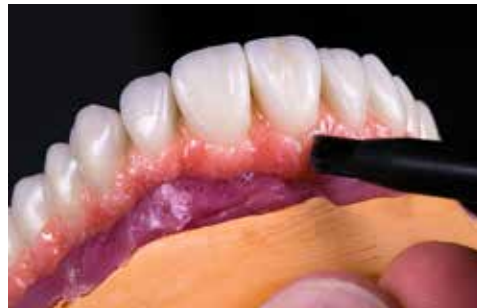

Use LP-Cream to paint onto the gum base material with a round brush. Afterwards push LP-Cream into the soft gum base.



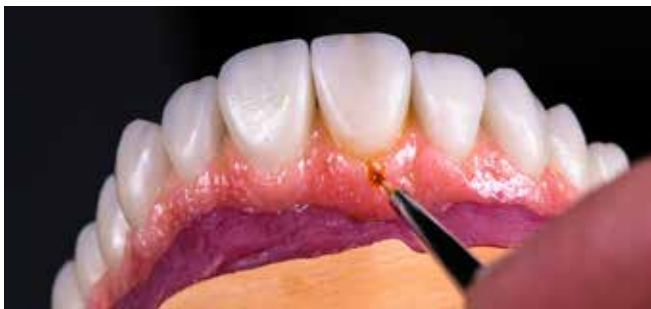

LP-B is used to create warmth at the junction of the tissue and the cervical part of the tooth. Alternatively OPTIGLAZE color Orange can be used.



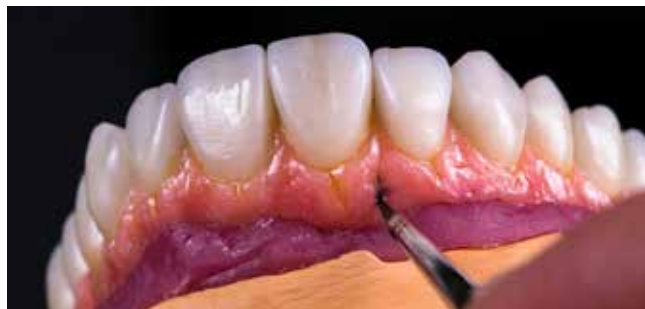

To create veins and blood vessels, use LP-Blue.



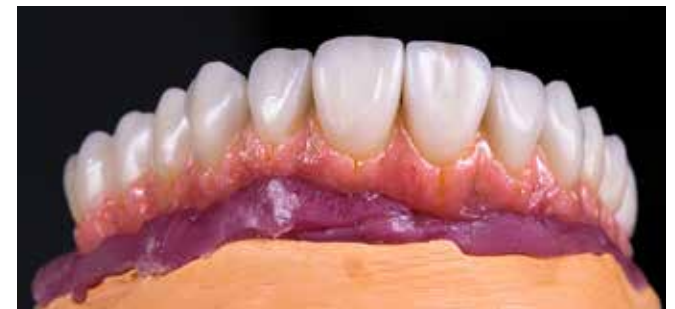

Result before light-curing. Light-cure.

Step 4 – Final shaping of the dento-gingival junction



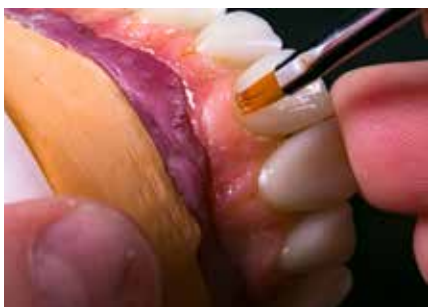

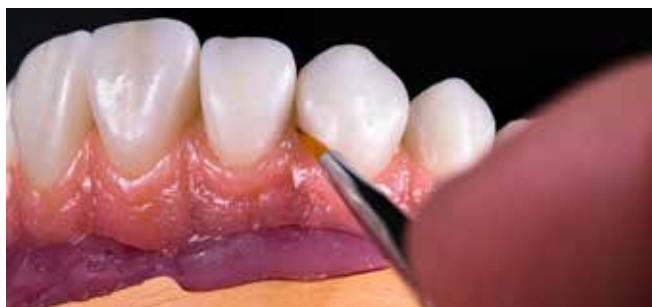

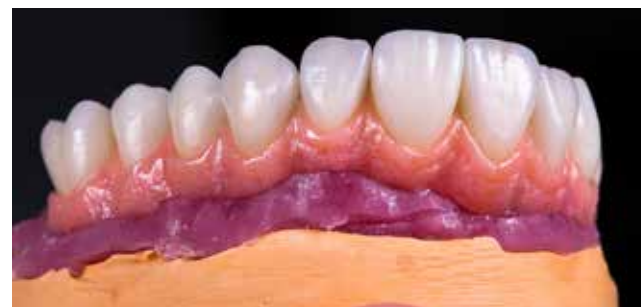

Apply GHB-3, as final layer to seal the lustre paint and to achieve 100% of the final shape and texture, trying to avoid any grinding.

Step-cure.



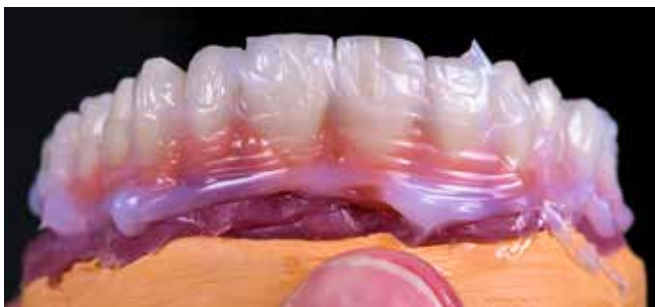

Full light-cure with AIR BARRIER.



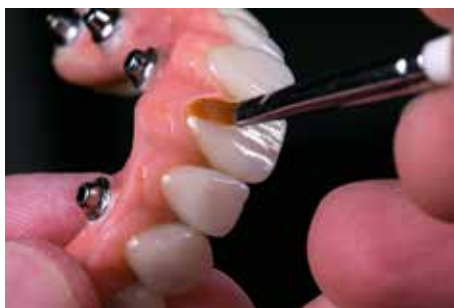

Apply G-Multi PRIMER onto the cervical part of the teeth.
Alternatively CERAMIC PRIMER II can be used.



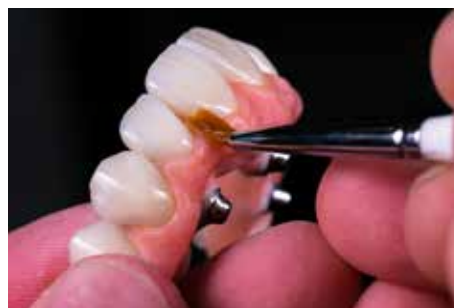

Use LP-CL to seal the margins.
Consistency can be adapted using diluting liquid.
Alternatively also OPTIGLAZE color can be used.

Final Result



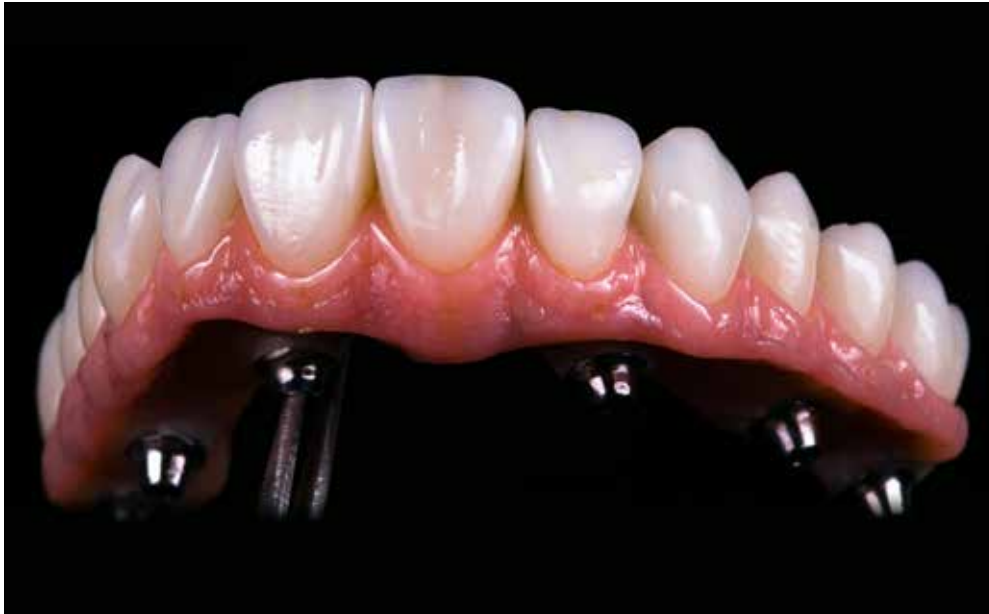

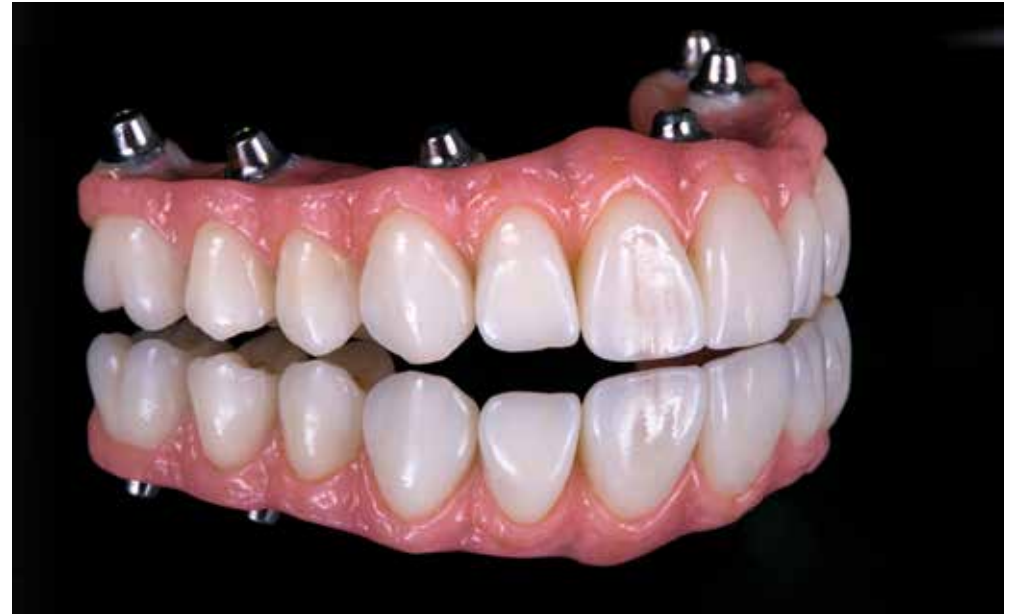

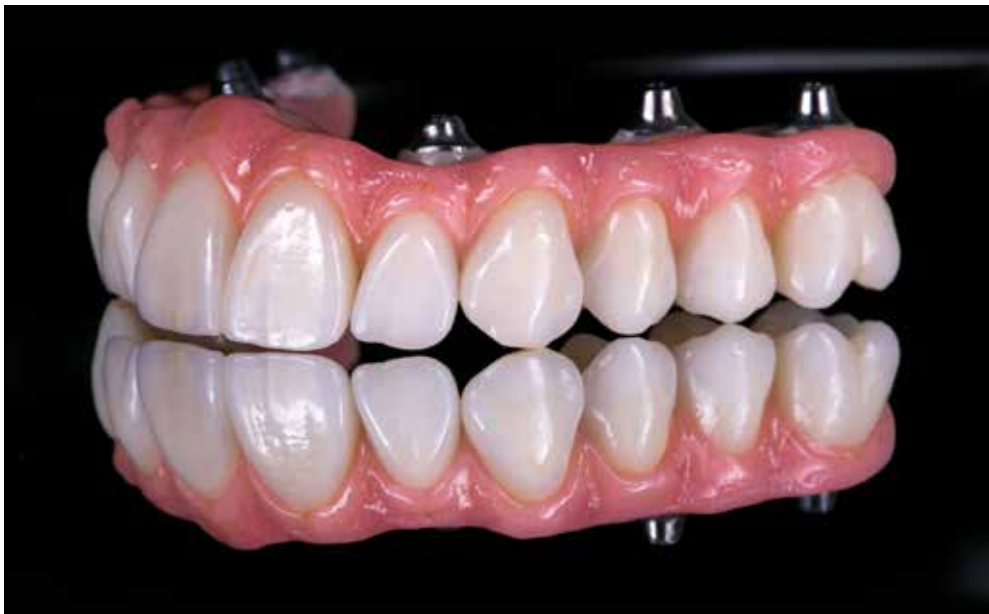

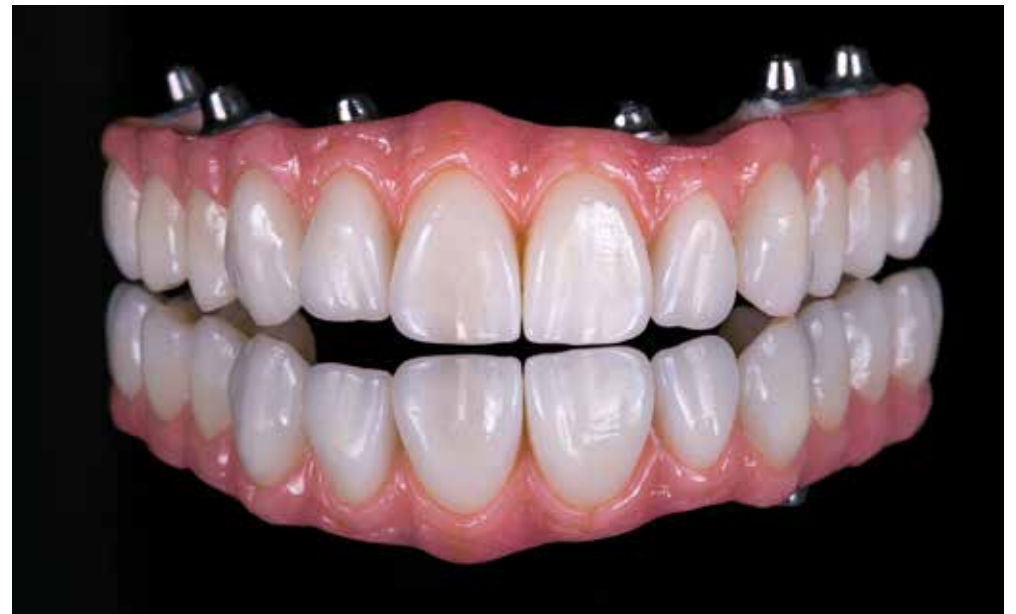

TEMPORARY RESTORATIONS WITH GC GRADIA® PLUS

BY STEPHEN LUSTY, UK



Stephen Lusty qualified in Cape Town, South Africa in 1996 and in 1997 he achieved his higher diploma winning the award for student of the year. He went on to work in crown and bridge labs in South Africa for 3 years before moving to the UK. Stephen has been involved in all aspects of dental technology over his career and since 2008 has run his Laboratory in Cornwall specializing in aesthetic dentistry. His passion for the 'art of dentistry' is what drives him to continue to strive for perfection, and throughout his career Stephen has attended courses delivered by some of the top technicians in the industry. In a normal day Stephen works closely with his clients, seeing patients for custom shade matching and finishing. Stephen takes pleasure in passing on this accumulated knowledge on his own courses, and is happy to tailor courses to the individual needs of the group in attendance.

Temporary restorations are far too often neglected due to cost and time restraints, but I believe that there is a method for every budget and time scale when working with a complete system like GC GRADIA® PLUS .

When taking on cases for temporary restorations, I assess the needs and budget available to decide what method I will use to produce the prototype restorations. How long must they last?

Are they being made prior to preparation or post preparation? is a digital solution viable? Is a reinforcement substructure necessary? Once these questions are answered I then decide which method to use. I separate these methods into 5 groups which are, the simple technique, the complex technique, the combined technique, the simple digital technique and the complex digital technique.

THE COMPLEX TECHNIQUE

This technique is essentially the traditional way of building up a crown in composite, and uses the Heavy Body part of the GC GRADIA® PLUS system in conjunction with the Lustre Paint Set. This is a method that I would use primarily on a long term temporary case that requires a substructure.



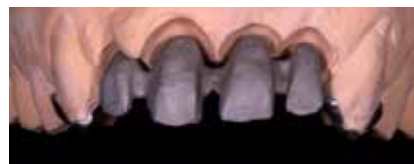

Metal treated with METAL PRIMER Z.



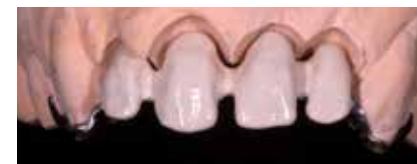

Opaqued substructure.



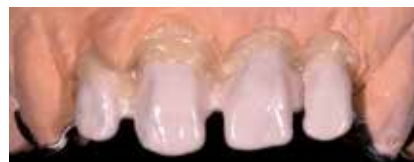

Deep Dentin.



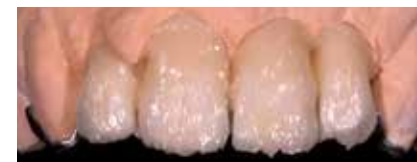

Various Dentins.



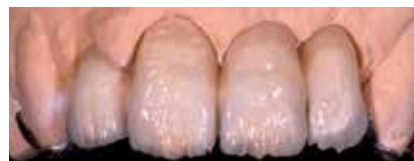

Lustre Paint.



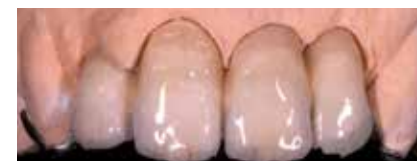

Light Body CLF.



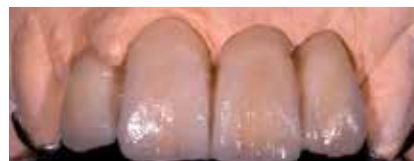

Enamel.



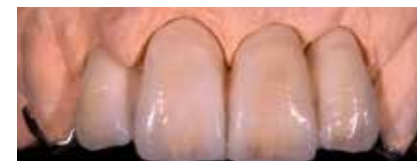

After polish.

THE SIMPLE TECHNIQUE

For shell temporary cases and very short term provisionals this technique is ideal. Using the GC GRADIA® PLUS Light Body rather than acrylic makes this technique easier and less technique sensitive, which in my opinion more than makes up for the higher cost of the material. The aesthetics can be greatly improved by adding the use of Lustre Paint.



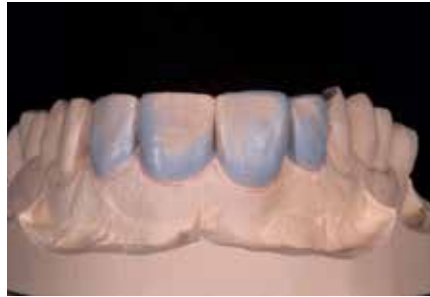

Correction of existing situation.



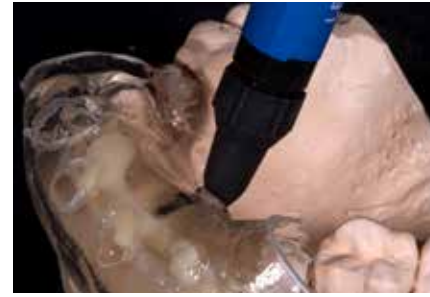

Setting up for injection of Light Body. I use the nozzle as a former so that the material can be injected without any fear of leakage.



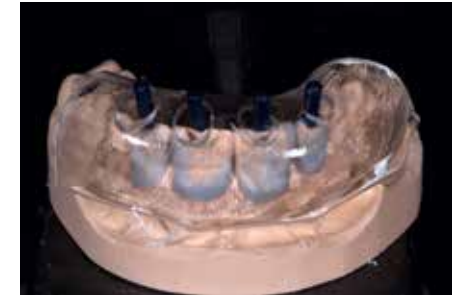

A vacuum formed template in order to apply compression to the injectable silicone.



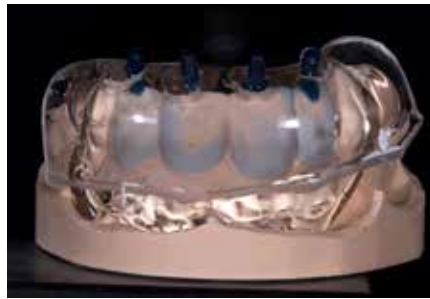

EXACLEAR injected onto the surface and compressed by the former.



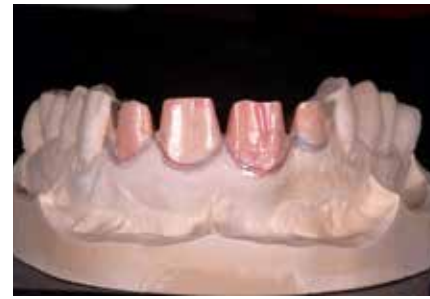

Model prepped, and coated with a silicone separator over preps, the rest of the model is separated with GC GRADIA® PLUS SEPARATOR.



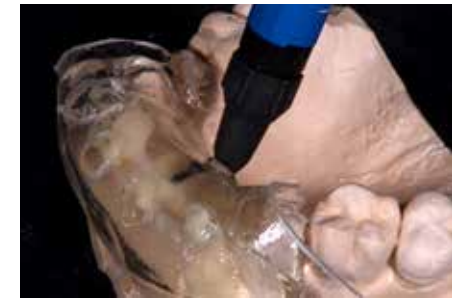

Injecting the Light Body.



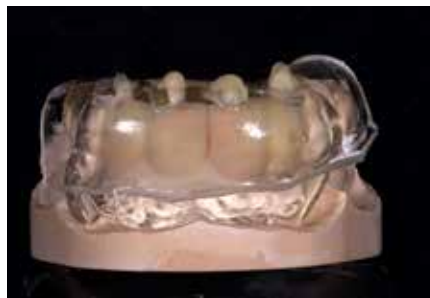

After injection, the composite is cured through the extremely clear EXACLEAR.



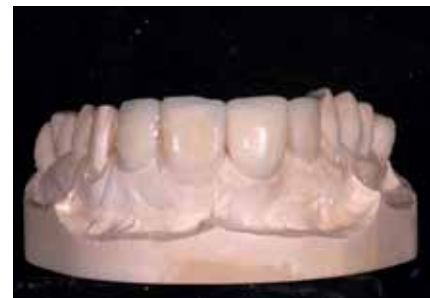

After removal from the silicone and cleanup of the vents.



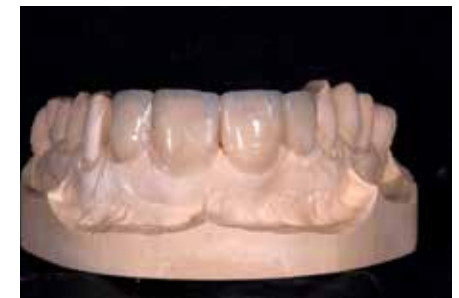

Shell temps finished with Lustre Paint.

THE COMBINED TECHNIQUE

This method is used when injecting the case is preferable but a more aesthetic outcome is desirable. Mostly I use this method for medium term implant temporary restorations for this technique Light Body, Heavy Body, and Lustre Paint are all used.



The wax up copied using the same technique as for the simple technique.



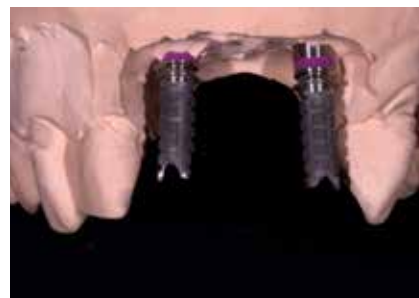

Temporary abutments sandblasted, and coated with METAL PRIMER Z.



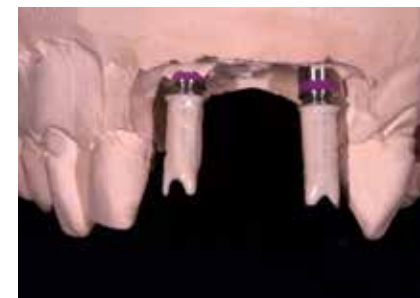

Paqued with GC GRADIA® PLUS Opaque.



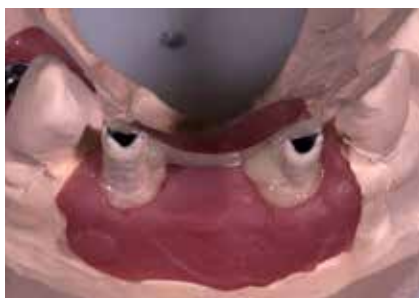

GC Stick reinforcement and Light Body injected into sulcus and cured.



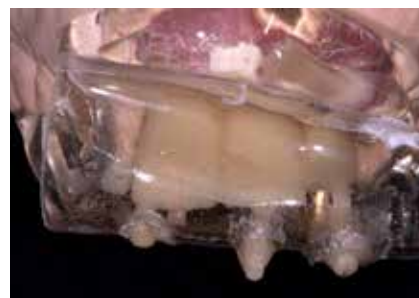

Injected and cured Light Body.



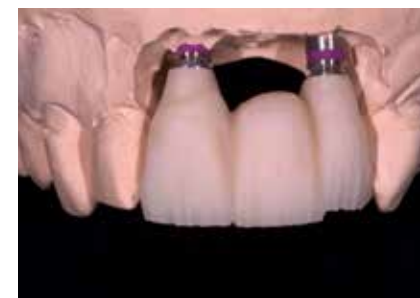

After clean up and cut back the restorations are lightly sandblasted, then treated with CERAMIC PRIMER II.



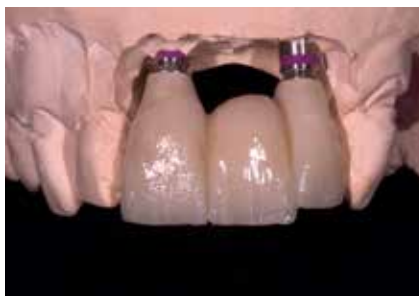

Surface modification with Lustre Paint. Covering with Heavy Body Enamel HB-E.



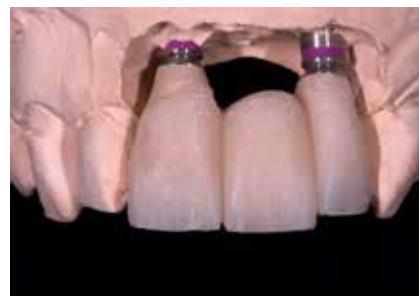

Final contouring is carried out.



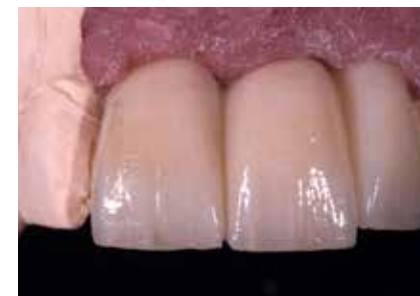

Final case glazed with Lustre Paint CLF and polished.

THE SIMPLE DIGITAL TECHNIQUE

Both the simple and combined techniques can be carried out using digital methods, for this either acrylic, or composite can be milled and modified using GC GRADIA® PLUS, when using Acrylic milled structure must be sandblasted and treated with acrylic primer prior to adding composite, and for milled blocks such as CERASMART™, CERAMIC PRIMER II should be applied after sandblasting.



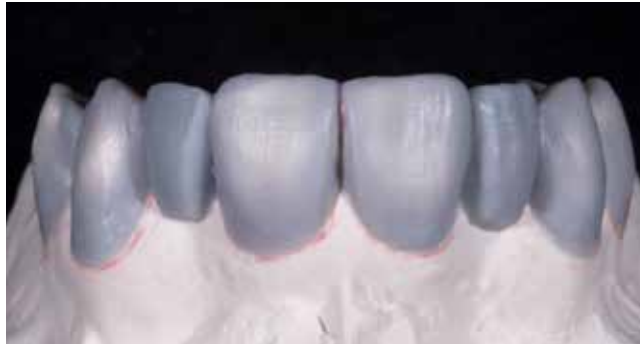

Wax up for copy scanning.



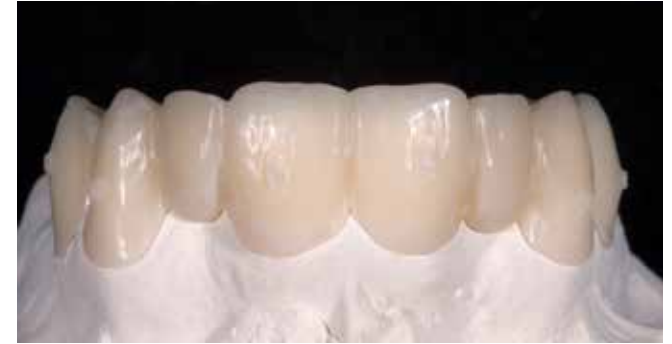

The copy milled hybrid ceramic structure.



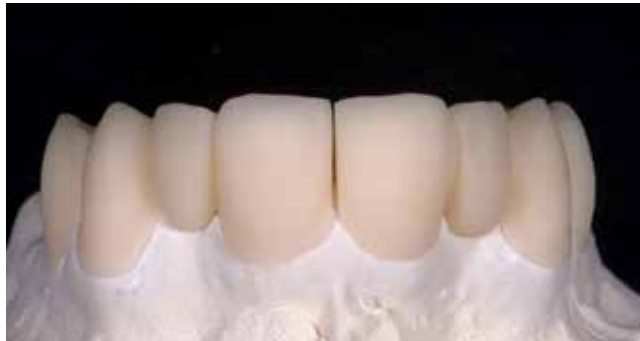

Trimmed and separated into desired unit sizes.



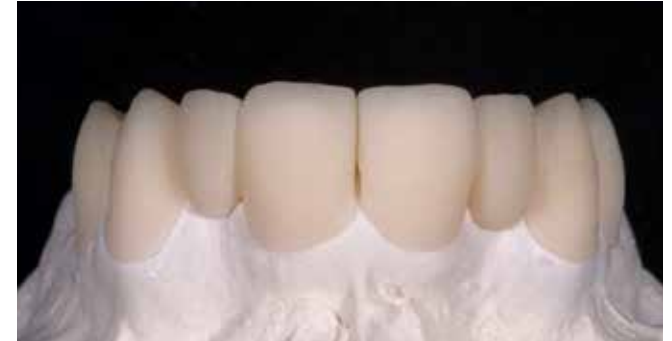

After sandblasting and treating with CERAMIC PRIMER II, the contact areas are corrected using Heavy Body.



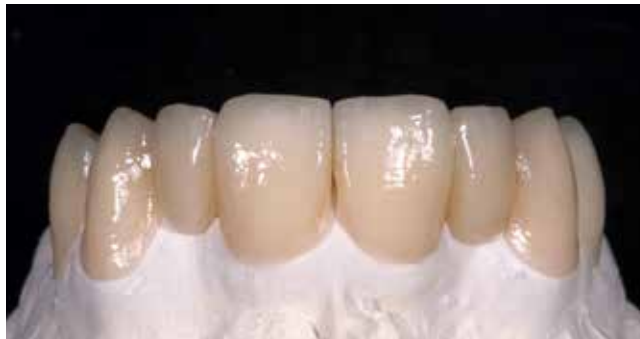

Finished using Lustre Paint.



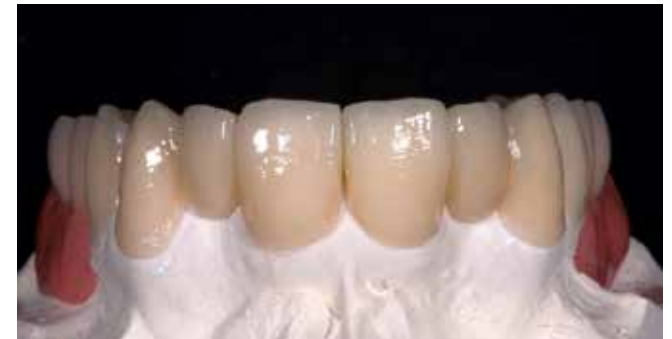

Ready for delivery with a temporary denture to spread the occlusal force.

THE COMBINED DIGITAL TECHNIQUE

These methods are all regularly used in my laboratory and GC GRADIA® PLUS has completely replaced acrylics for temporary restorations, I believe that due to this I have reduced my processing times which to me is far more valuable than the cost difference of the materials. As an added benefit my clients, and more importantly their patients are receiving temporary restorations which can last as long as they need to, they also do not pick up stains as easily as acrylic temporary restorations, so there is no longer the need to avoid curries, tea, and red wine due to the fear of discoloured teeth. Making your prototype restorations using GC GRADIA® PLUS is definitely a 'value added' approach.



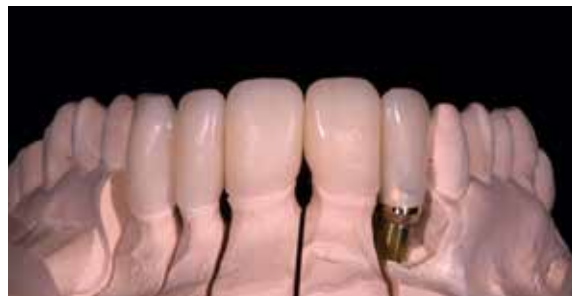

Substructure milled in Cerasmart by CERASMART™ (GC Tech Milling Centre - Leuven).



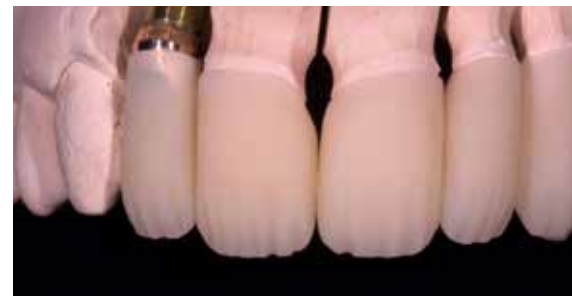

Crowns are cut back sandblasted and coated with CERAMIC PRIMER II.



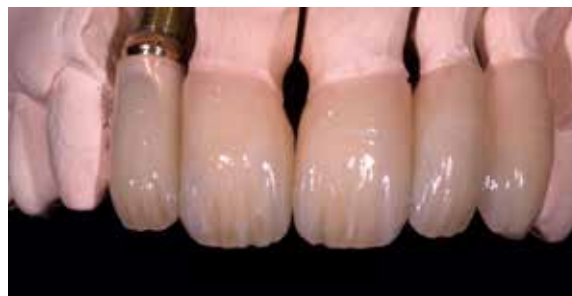

Lustre Paint is used to modify the crowns internally.



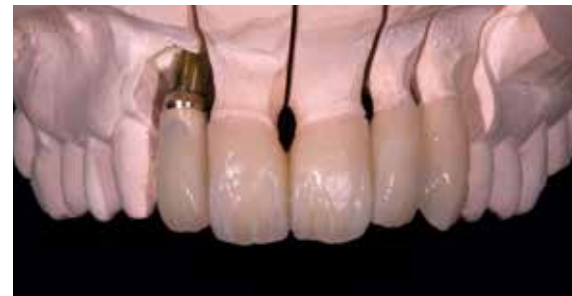

Heavy Body enamel is used to complete the form of the crowns.



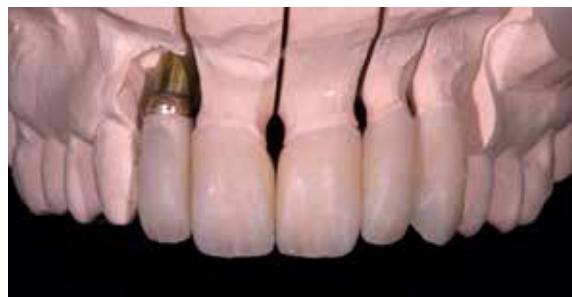

Shaping is completed using diamonds and silicone wheels.



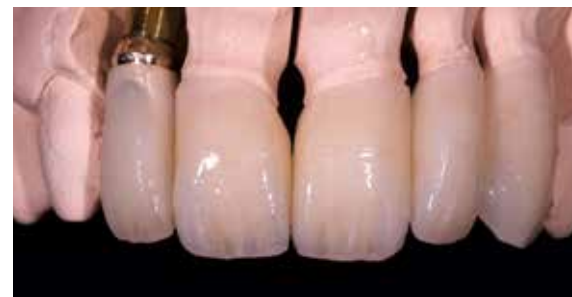

All lustre is achieved through polishing or Lustre Paint CLF, or a combination of both.

Clinical step-by-step with GC GRADIA® PLUS composite, luted with G-CEM LinkForce™

BY DR. RAFAŁ MĘDZIN, POLAND



Dr. Rafał Mędzin is a lecturer and trainer in cosmetic dentistry, aesthetic restorative techniques and dental photography, as well as a consultant in product development and clinical research. He obtained his dental degree in 1996 at the Pomeranian Medical Academy, Faculty of Dentistry, in Szczecin, Poland. In 1999 he earned Postgraduate Specialisation in General Dentistry and in 2012 graduated Postgraduate Curriculum of Oral Implantology at the JW Goethe University in Frankfurt, Germany.

Together with his wife and father, Dr Mędzin runs the Dentura Clinic and Lab in the city of Gryfino, Poland.

Dr Medzin specialises in aesthetics and prosthetic rehabilitation on natural teeth and implants, as well minimally invasive dentistry, CAD/CAM technologies and dental macro photography. In 2011 he achieved a world first when he gave a dental presentation in real 3D in Warsaw, on the biggest 3D 4K cinema screen in Europe.

His main interests outside of dentistry are martial arts and shooting. He holds a 1st dan black belt in aikido and is a certified ISSF sport-shooting instructor.

Indirect composite restorations in the posterior zone: probably one of the best options

In spite of the many advantages that ceramic restorations have to offer, they have some drawbacks as well, such as wear of the antagonist and brittle catastrophic failures. That is why, for some particular cases, indirect composite restorations are preferred. High-strength indirect composites have the advantage of inducing less marginal chipping of the enamel around the margins of the restoration and they have better long-term stability on margins. According to available studies, indirect overlay composite restorations also exhibit better fatigue resistance and fracture propagation of posterior endodontically treated teeth^{1,2}.

With indirect composite restorations, the enamel wear rate and total wear rate are more favourable than with ceramic restorations³. Moreover, composite restorations on implants present similar dynamic responses to load (damping behaviour) when compared to natural teeth using a simulated periodontal ligament⁴ and they showed significant higher survival rate when compared to ceramic onlays and crowns in clinical trials⁵. We have been using composites for those cases more than 10 years long with really satisfactory results.

The following article describes the use of a new indirect composite, GC GRADIA® PLUS and the intra-oral luting procedure.

Case Report

A 38-year-old female who had received no significant dental health care for approximately five years was referred to our practice. She complained of unsatisfactory tooth function caused by missing teeth and defective restorations in the posterior area. She had no significant medical problems and claimed she did not use alcohol or tobacco. After a detailed examination we prepared a treatment plan, placing high importance on achieving good periodontal health and the active treatment of carious disease. Due to insufficient endodontics, our next step was non-surgical root canal treatment (NSRCT) revision of tooth 46, while the missing tooth 47 was replaced by an implant following cone beam computed tomography (CBCT) planning.

Successful osseointegration was achieved after three months, at which time we started restorative procedures. Using the GC GRADIA® PLUS, a nano-hybrid light-cured composite system from GC in both cases, we prepared a composite overlay for tooth 46 and a screw-retained restoration for implant 47. To optimize the long-term stability of the material, we advise to carry out an additional thermal polymerisation of the restorations in a nitrogen atmosphere in the furnace to increase the conversion level up to 90-95 %⁶.

A first implant reconstruction was placed and the access hole was closed with laboratory-prepared composite "cork" cemented with G-CEM LinkForce™ luting cement. We recommend to sandblast the restoration freshly just before the cementation. The same material was used for the final adhesive cementation of the 46 overlay.



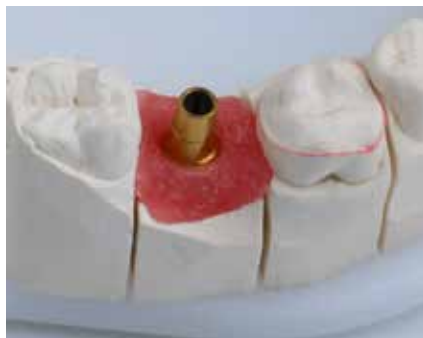

Figure 1: Working model with gingival mask and straight abutment



Figure 2: Straight abutment mounted on the lab analog



Figure 3: Sandblasted abutment treated with GC METAL PRIMER II. A universal primer like G-Multi PRIMER can also be used. Functional phosphate-based monomers (MDP) will promote a strong bond between the metal surface and the composite luting



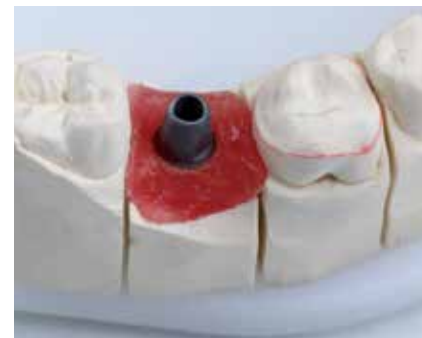

Figure 4: Isolation was placed on the onlay preparation



Figure 5: The abutment covered with GC GRADIA[®] PLUS Opaque (A3 combination). A first layer of GC GRADIA[®] PLUS was placed on the onlay



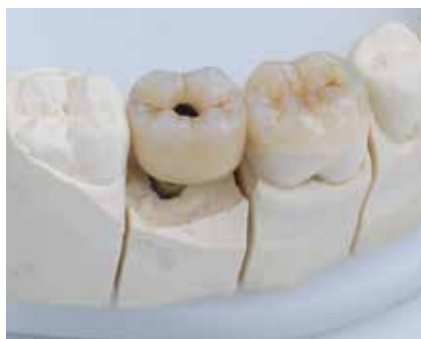

Figure 6: Final restorations on the model - screw access hole visible



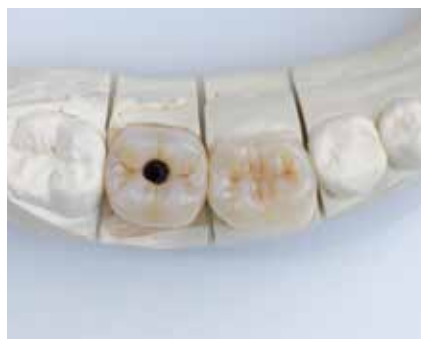

Figure 7: Final restorations on the model - screw access hole visible



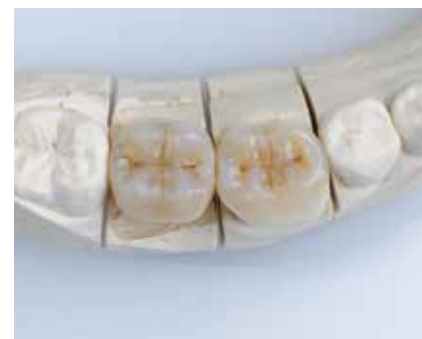

Figure 8: Composite "cork" within the implant access hole



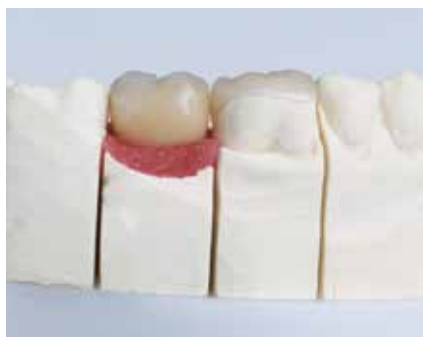

Figure 9: Final restorations with gingival mask - lateral view



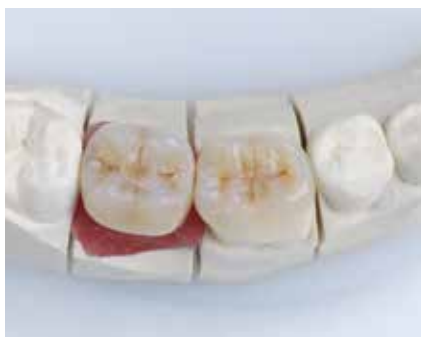

Figure 10: Final restorations with gingival mask - occlusal view



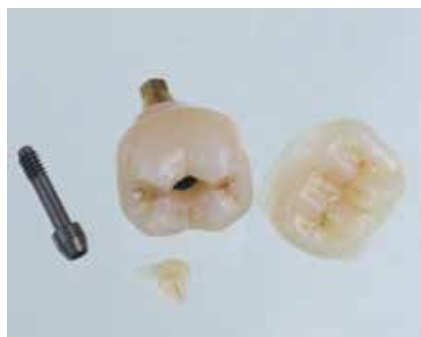

Figure 11: Final restorations with the access hole "cork" and clinical screw





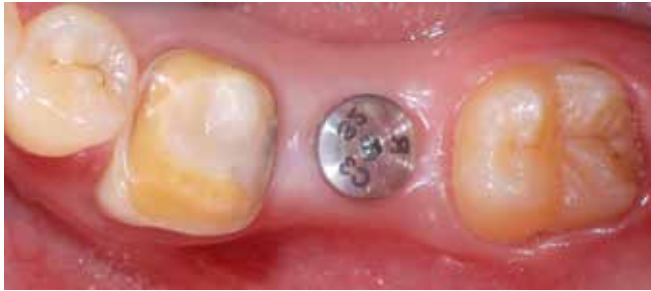

Figure 12: Onlay prep and the healing screw



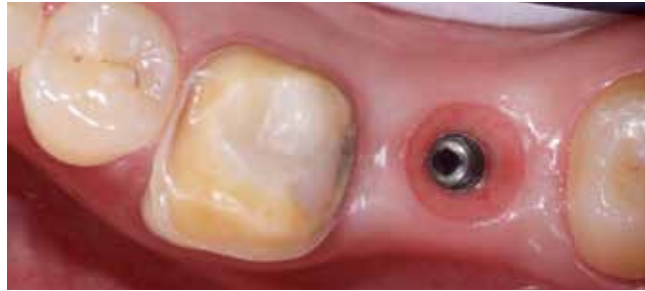

Figure 13: Soft tissue contour - close-up view



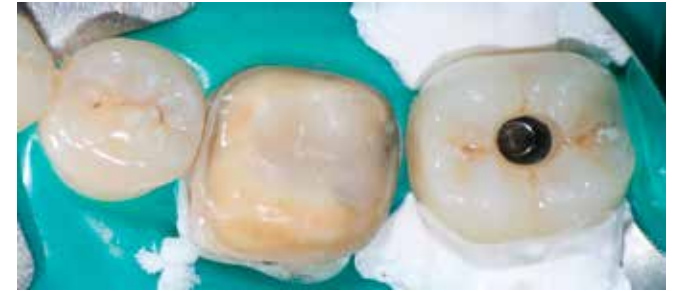

Figure 14: The hybrid (titanium-resin) implant restoration was screwed directly onto the implant. Rubber dam isolation with the clamp covered with plumber's tape to preserve the restoration surface



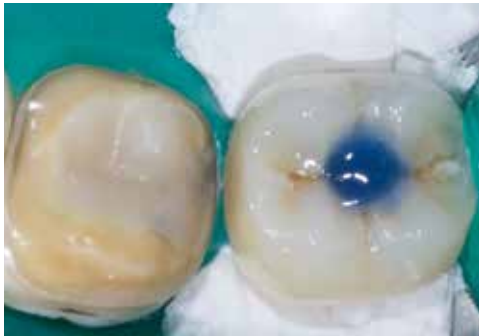

Figure 15: Refreshing of the sandblasted surface of the access hole. Screw head was protected earlier with hot gutta percha



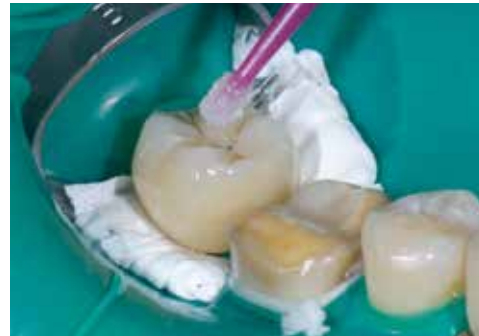

Figure 16: G-Multi PRIMER application



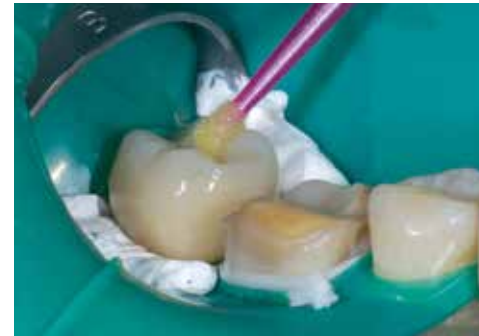

Figure 17: G-Premio BOND was applied



Figure 18: G-CEM LinkForce™ was delivered directly into the access hole and composite "cork" was bonded



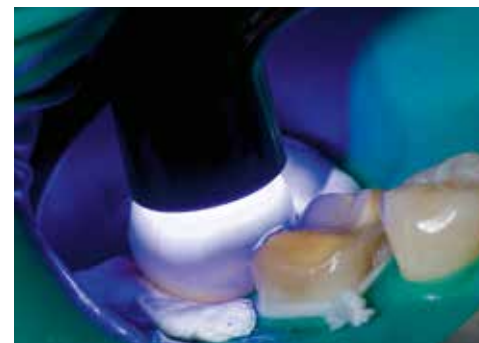

Figure 19: Light-curing - 20s

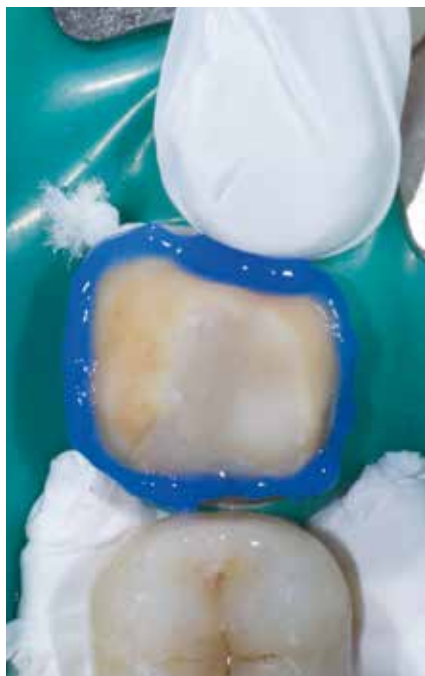

Figure 20: Selective etching of the enamel - 15s



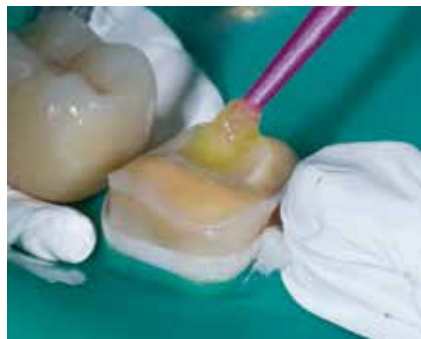

Figure 21: G-Premio BOND application



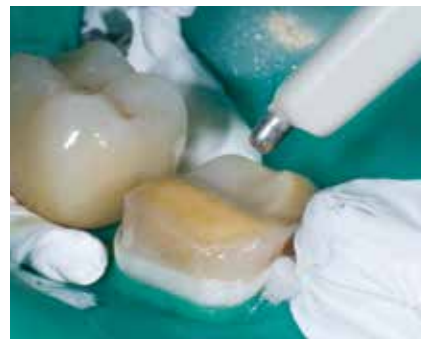

Figure 22: Air drying of the bonding agent



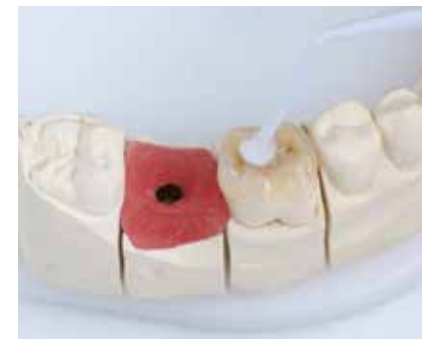

Figure 23: Pick-up stick for onlay



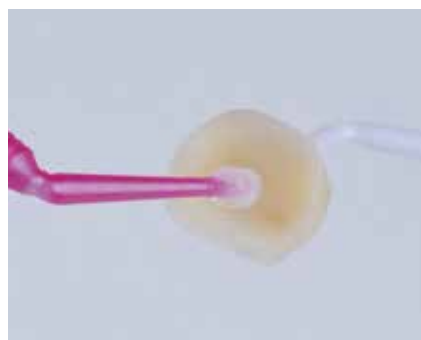

Figure 24: Sandblasted composite surface covered with G-Multi PRIMER

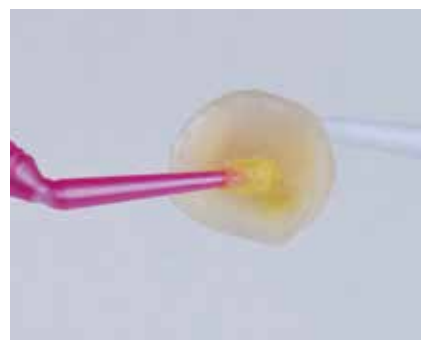

Figure 25: Application of the G-Premio BOND



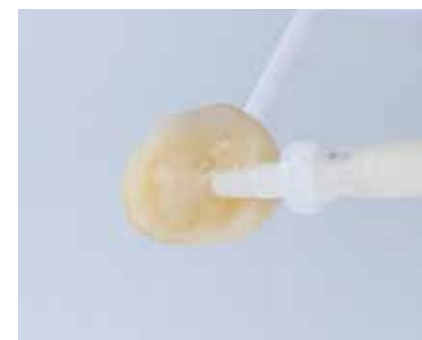

Figure 26: G-CEM LinkForce™ applied directly onto the onlay surface from automix syringe



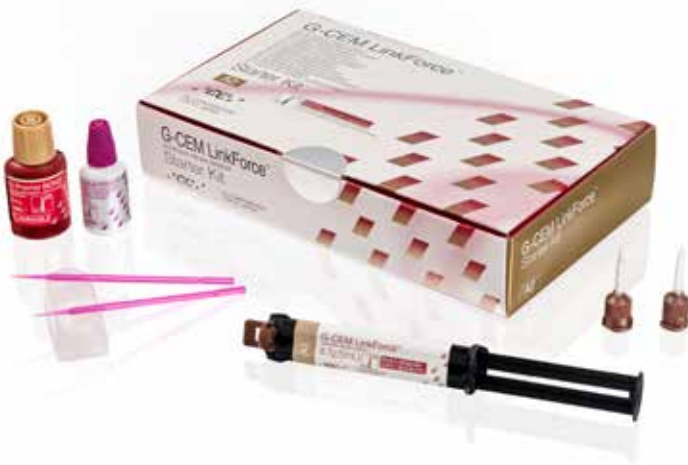

Figure 27: G-CEM LinkForce™ applied directly onto the onlay surface from automix syringe



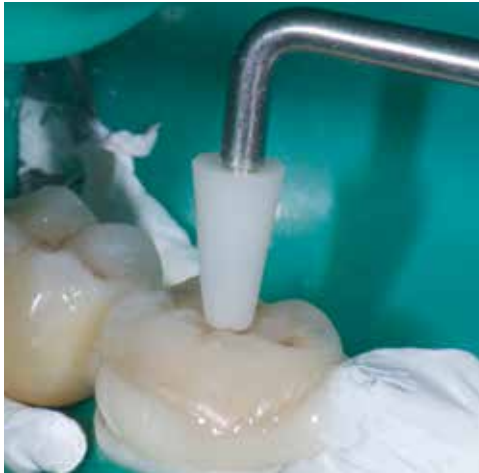

Figure 28: Onlay stabilized by an instrument, cement excess visible



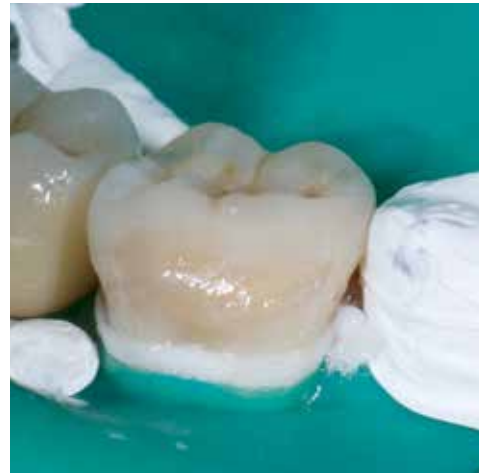

Figure 29: G-Cem LinkForce™ excess was removed before polymerization



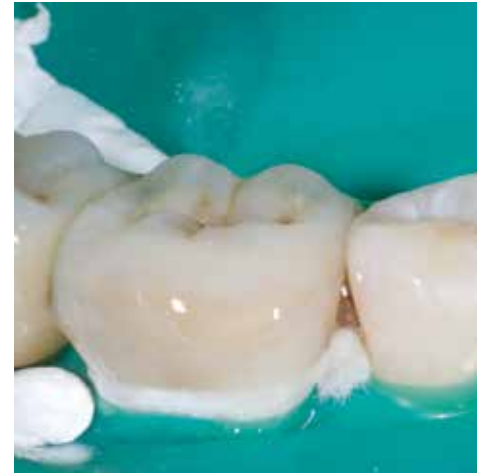

Figure 30: GC GRADIA® PLUS AIR BARRIER was applied on the margins for the final polymerization



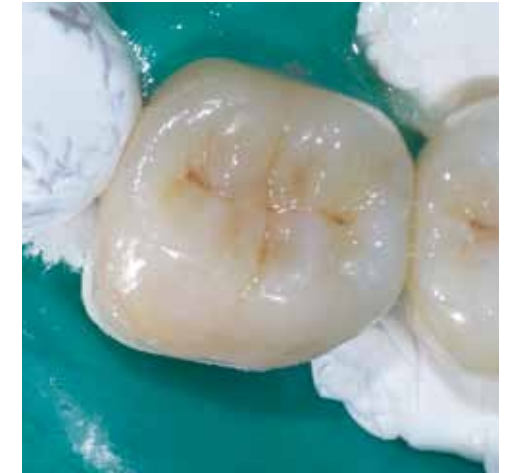

Figure 31: Restoration after the initial light-curing



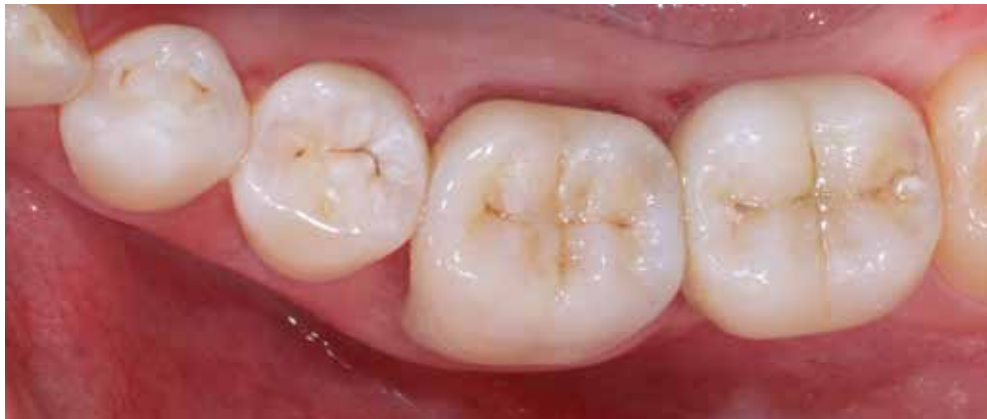

Figure 32: Final result - occlusal view



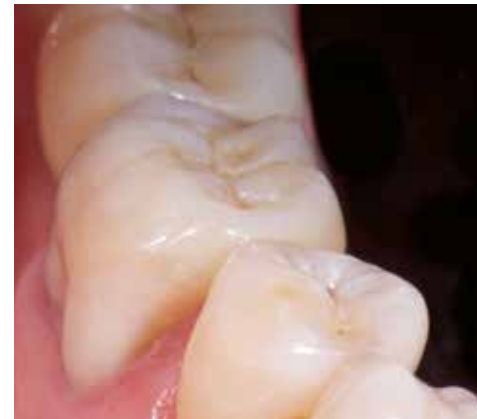

Figure 33: Natural effect of the final restorations compared to the existing dentition

1. P Magne, A Knezevic. Influence of overlay restorative materials and load on the fatigue resistance of endodontically treated molars. *Quintessence Int.* 2009 Oct;40(9):729-37.
2. P Magne. Virtual prototyping of adhesively restored, endodontically treated molars. *J Prosthet Dent.* 2010 Jun;103(6):343-51.
3. KH Kunzelmann, B Jelen, A Mehl, R Hickel. Wear evaluation of MZ100 compared to ceramic CAD/CAM materials. *Int J Comput Dent.* 2001 Jul;4(3):171-84.
4. P Magne, M Silva, E Oderich, LL Boff, R Enciso. Damping behavior of implant-supported restorations. *Clin Oral Implants Res.* 2013 Feb;24(2):143-8.
5. E Oderich, LL Boff, AA Cardoso, P Magne. Fatigue resistance and failure mode of adhesively restored custom implant zirconia abutments. *Clin Oral Implants Res.* 2012 Dec;23(12):1360-8.
6. GH Lombardo, CF Carvalho, G Galhano, RO Souza, CA Panavelli. Influence of additional polymerization in the microhardness of direct composite resins. *Cienc Odontol Bras.* 2007 Apr; 10 (2): 10-15.

FIRST IMPRESSIONS

BY MARK BLADEN, UK



Mark Bladen is a dental technician with over 30 years experience in many aspects of dental technology. He runs his own laboratory in Worcester specialising in ceramics and implant work. He has demonstrated all over the world, has run numerous courses and has had articles published in many of the major dental publications.

INTRODUCTION

Gradia Composite has been on the market for over 15 years with great success but now new on the market we have GC GRADIA® PLUS utilizing the latest Nano technology. I am showing in this article my first full arch implant restoration - like any new material it will take time to fully master the potential of the new concept. There are aspects of my approach and technique I would refine, the overall results were pleasing to the Patient, clinician and myself and we all remarked that the restoration looked like a sintered ceramic. Having made many provisional units I quickly found this material and system very easy to work with and studying these temporaries after 3 months they looked like the day they were fitted which gives me assurance this will be a long lasting alternative to ceramic with the added benefits of shock absorbency of a composite.

THE SCIENCE

GC GRADIA® PLUS is a Nano- Hybrid Laboratory composite with high physical properties for both heavy body and light body choices and has a modular concept utilising a refined number of components to reproduce all shades and effects needed. It's very easy to polish due to its high compacted surface. It has a flexural strength of 160 MPA and surface hardness of 60HV and is radio opaque. I have found the material has a brightness, translucency and chroma that compares to ceramic, fitting into the Initial family colour concept.

Images 2 and 3 show the microscopic surface of this high density and homogeneously dispersed ultra fine filler into the matrix material and only needs light-curing.

Fig. 1: Original Gradia larger particles less compacted.

Fig. 2: GC GRADIA® PLUS Heavy Body material.

Fig. 3: GC GRADIA® PLUS Light body material.

Intended Use & Introduction

Components

Color Chart

Characteristics

Clinical Procedures

Composite Build-up Procedure

Step-by-Step

Studies Physical Properties

Case Presentations

Questions & Answers

Related Products

Item List

THE CASE

I started the case at the point where the patient had a full upper denture which she was very pleased with in appearance and teeth position and wanted this replicated in the final screw retained bridge. The denture was seated on viscogel on earlier placed 4 Straumann regular tissue level implants. Bite registration was recorded and I mounted the models on the Articulator and set up stock teeth and added wax to the areas lacking contour around long contact areas. On the first try in I created gum work to reproduce lost tissue but the patient did not like this and preferred the lengthened tooth situation with small tissue reproduction. The try in was seated using 4 bite registration aids and the occlusion was checked and I refined and tooth positions. I adjusted the soft tissue on the model to give appropriate shape to apply slight pressure for final work and very importantly cleaning spaces either side of implant heads (Fig. 4, 5, 6).



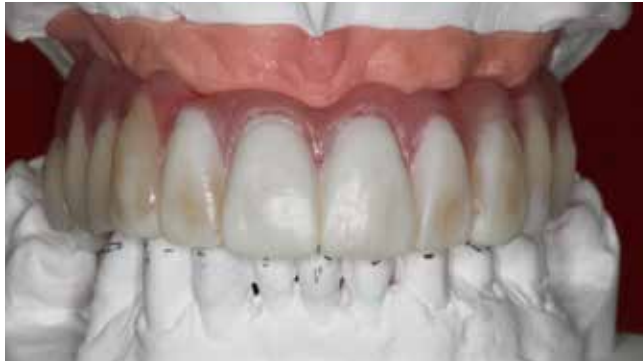

Fig. 4



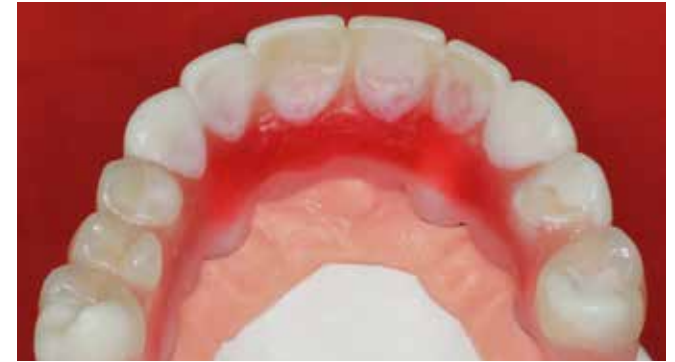

Fig. 5



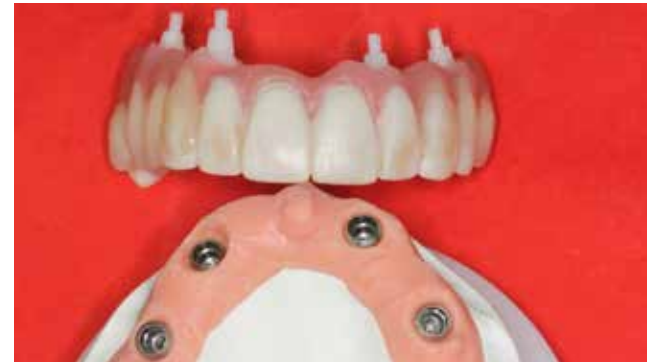

Fig. 6

THE FRAME

As this was a Straumann implant case I sent the try in and model with soft tissue to Createch where implant positions and outline for final positions are scanned and reduced in the software by between 1.5 mm and 1mm. This reduction supports the composite and also allows space for any aesthetic requirement. In this case we could use straight screw channels on all 4 implant positions, but this is not always the case and with Createch you can have an option to angulate these screw channels utilizing their special screw driver. After a week the Cobalt Chrome framework arrived, the fit was perfectly passive with a precision that would



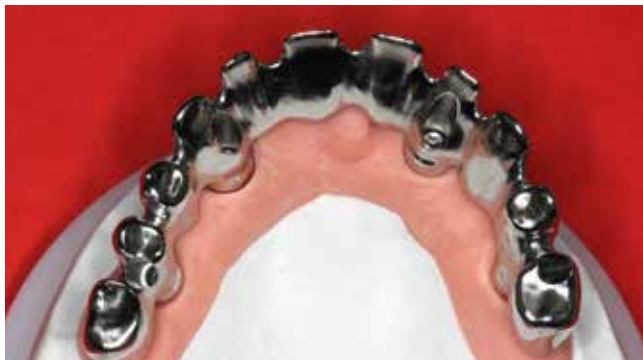

Fig. 7



Fig. 8

be very difficult to achieve by manual methods. The clinician requested CC but we could have had the frame in Titanium which would have of course been lighter; the bond strength to both metals would be almost identical (Fig. 7, 8, 9).



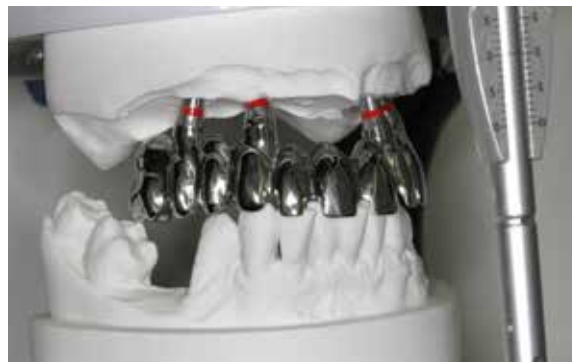

Fig. 9

After checking on the articulator for correct space and position the treatment of the metal is begun by sandblasting at 2.5 bar - I use 120 micron silica sand to give the correct surface roughness then I blast with a clean airline then treat the surface with a thin layer of GC METAL PRIMER Z and allow to dry – there is no need to light-cure (Fig. 10).



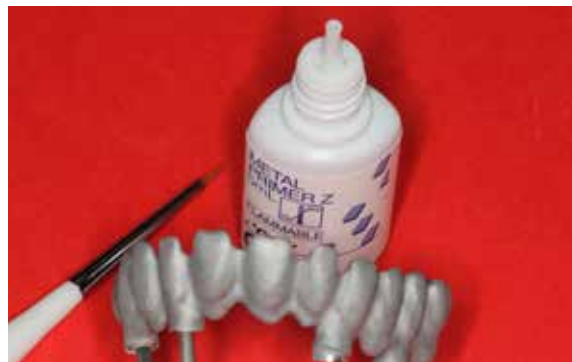

Fig. 10

Then we need to apply a thin layer of the GC GRADIA® PLUS opaque over all areas that need to be veneered. I light-cure with the New Labolight Duo which incorporates Blue and Violet LED lights either in step light mode or turntable multi directional mode - most curing units on the market will also work perfectly. Cure for 1 min in the turntable mode (Fig. 11, 12).



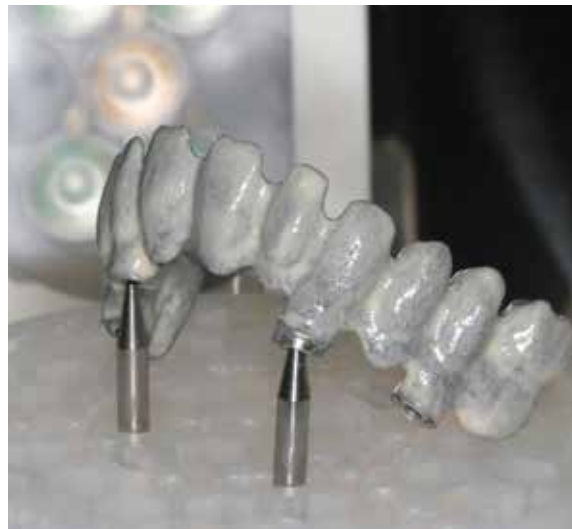

Fig. 11



Fig. 12



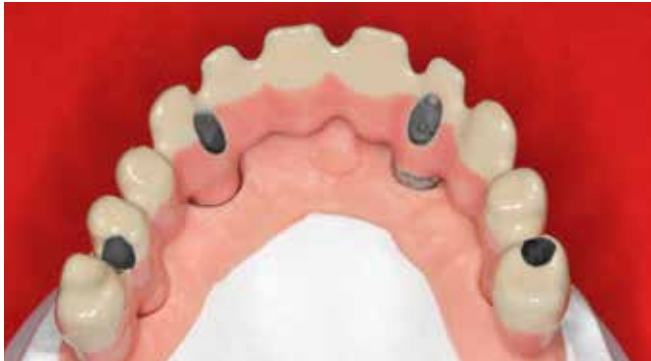

Fig. 13

After curing, apply one or two more layers until the metal cannot be seen. This is easily achieved as the opaque paints on very easily, covers very well and produces a bond areas and use lighter shades towards the incisal areas and pink opaque underneath gum areas. Cure at each layer for at least 1 min. (Fig. 13, 14).

INJECTION OF THE ONE BODY

Included in the system are light bodied ABC and D shaded One Body materials with the same physical properties throughout. These can be injected into a clear silicone mould and cured to produce a finished shape quickly and accurately so for this case I have chosen to use the A One Body which is a combination of Dentine and Enamel as my base position. After fixing the model with the diagnostic wax up on it and attaching 4 x 2mm sprues, block out access holes with wax then fill the mould (in this case using the Anaxdent clear silicone) and allow to set. Carefully remove diagnostic set up and screw down the opaqued framework on the model on at least 3 screws. Clamp down the mould and inject from a posterior sprue channel the A One Body - you can inject most of the bridge with the first sprue but to perfectly complete attach syringe to an anterior channel and inject until all areas are filled through to the sprues.



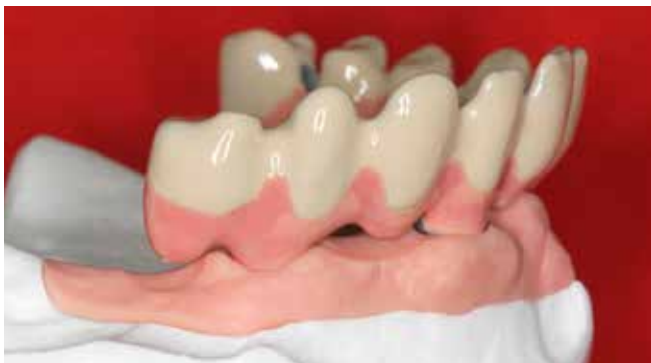

Fig. 14

Before curing, put the flask in a dark area e.g a drawer then wait 5 mins. You will be able to see the composite flow from the sprues - this is trimmed and put back in the dark and the process is repeated until the composite stops flowing. If this part is not performed before curing an inaccurate reproduction of the diagnostic will occur and the occlusion will be high and dimensions will be distorted. Now cure in full mode for at least 5 mins, in a conventional curing unit. It is best to cure in two sessions to reduce heat but in the LED unit no heat is produced. Once cured remove from flask, cut off sprues, open out the access holes and screw down to the model. In this case when checked on the articulator there was absolutely no dimensional changes, occlusion did not open the vertical post and it even held shimstock so was an exact reproduction of the try in (Fig. 15, 16, 17).



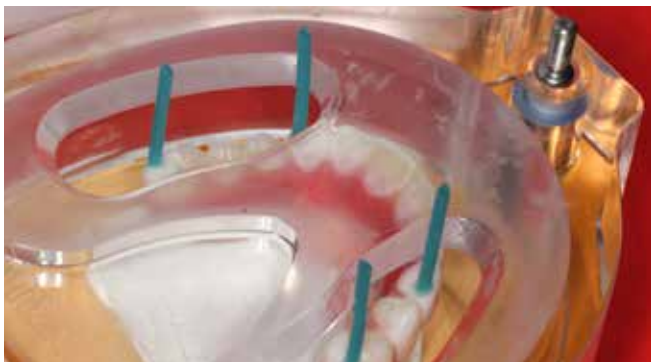

Fig. 15



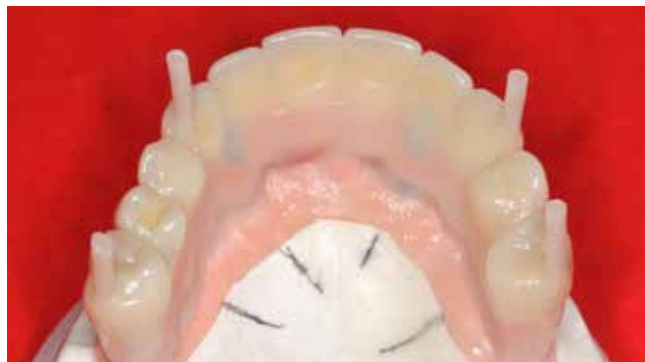

Fig. 16



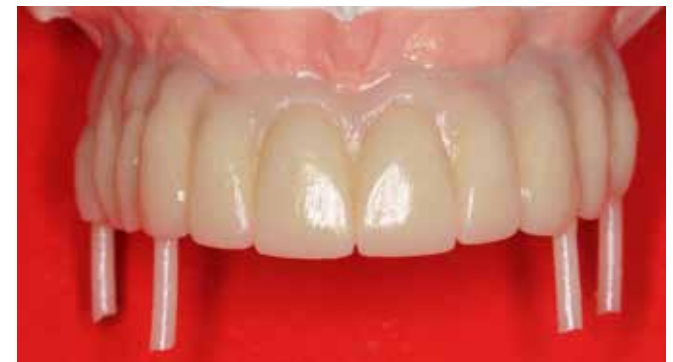

Fig. 17

To customise the bridge I cut back the buccal faces of all the units by about 0.5mm and formed the heavy body dentine which in this case was A2, the dentine materials possess enough chroma to match the Vita shade guide even when formed in very thin layers (Fig. 18, 19).



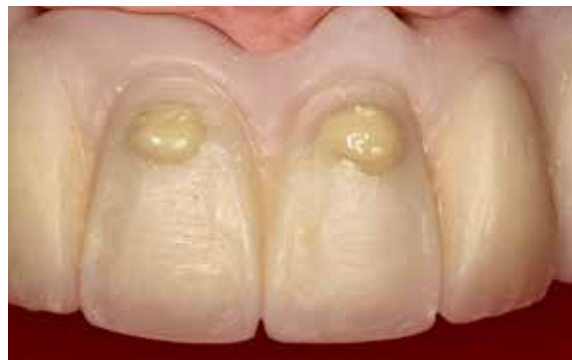

Fig. 18



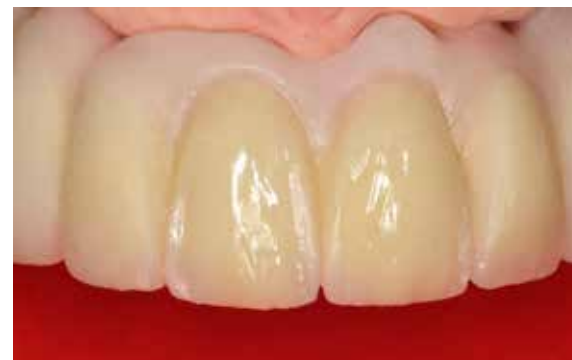

Fig. 19

The dentine is thinned towards the incisal to allow chosen translucent layering to be placed. There are many different choices within the system for translucent effects but in this case I used the clear florescent light body but you can also use the CLF in the heavy body. Light-cure to fix for 30 seconds is ok but I cured for 1 minute. After, I finalised the shape by using a combination of the Enamel Light more towards the mesial faces and Enamel Dark over distal areas of the teeth and light-cured for 1 min. (Fig. 20, 21).



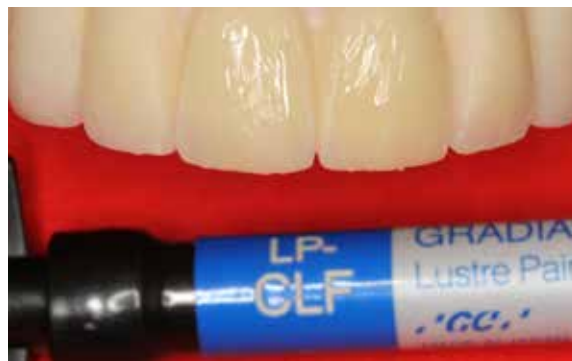

Fig. 20



Fig. 21

For the tissue areas we have some very nice choices to copy natural gum in both LB and HB. In this case I used the Light body 1 and 2, although you can also customise before using these with the lustre paint intense colours or mix them in.

The LB Gum colours can be used with a brush and for example the darker shade can be run through the light one to produce a veining effect then cured to fix. When modeling is complete I give a long cure of 5 mins to make sure everything has been fully cured (Fig. 22, 23).



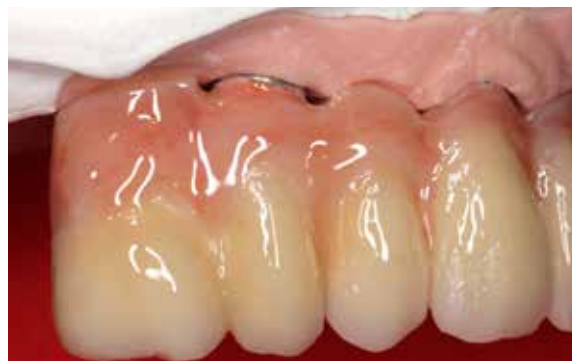

Fig. 22



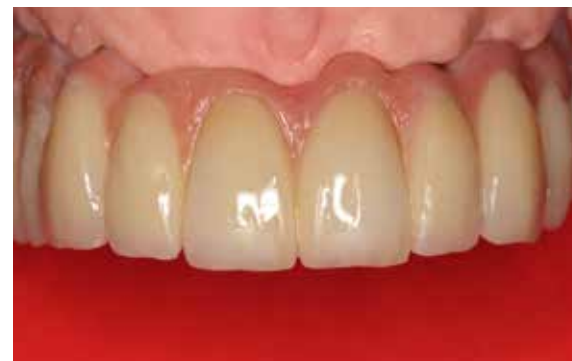

Fig. 23

Surface contouring is easily achieved as the surface is similar to trimming ceramic. I use diamonds and tungsten burs and complete the final surface details using green stones and silicones, pumicing on the lathe also helps to produce a great pre polished surface. GC GRADIA® PLUS easily polishes using composite polish and for the final lustre I use a cream acrylic polish with Robinson brushes and soft mops as I feel it is still best to manually polish (Fig. 24, 25, 26,27).



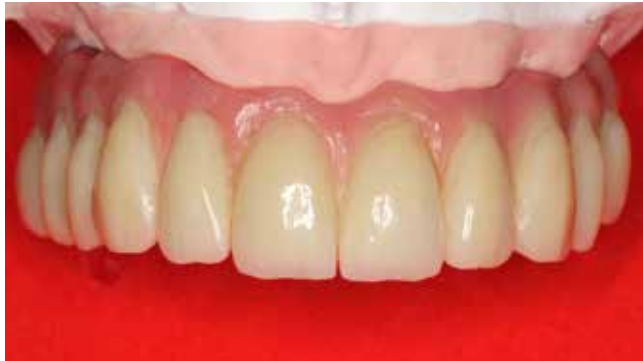

Fig. 24



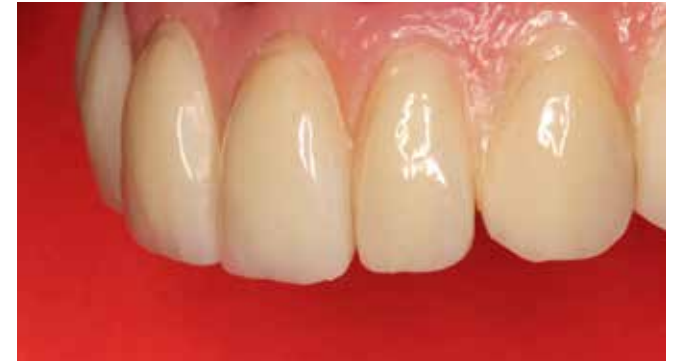

Fig. 25



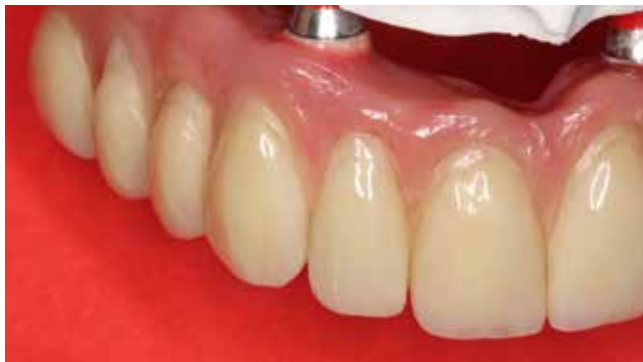

Fig. 26



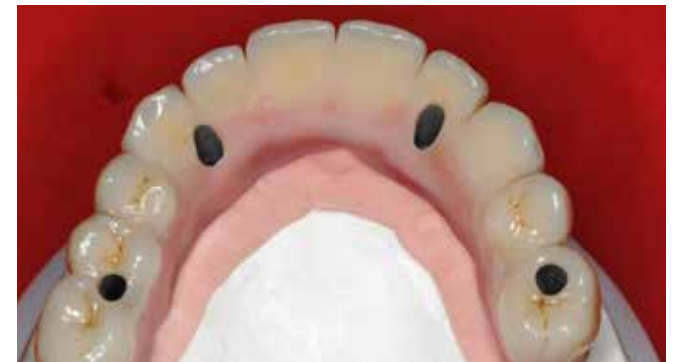

Fig. 27: Finished screw retained bridge

CONCLUSION

The clinician and myself could not tell this work was not made from a sintered ceramic in the look and feel but with the added advantage that it can be easily and safely added to, as in this case at the two week recall we needed to add gum material in a couple of areas at the interface of the tissue. If this was ceramic, it would have been a risk to fire again in the furnace especially after a longer time in the oral environment. However, we easily added the material in the surgery after grinding the polished composite and by using the ceramic primer to re-establish the bond. The patient is very happy with the result. I think this type of ceramic composites have a big future within many aspects for our daily work and look forward to trying to master this beautiful material (Fig. 28, 29, 30, 31, 32).



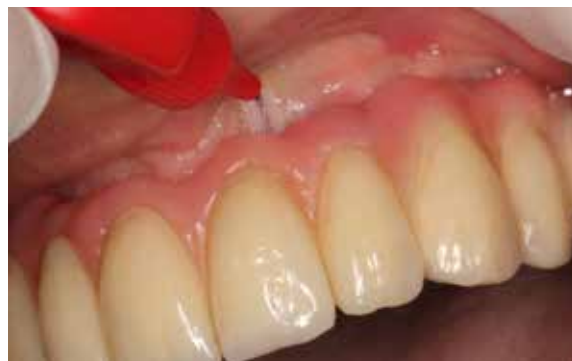

Fig. 28 – Checking that patient can clean through the implant shoulders.



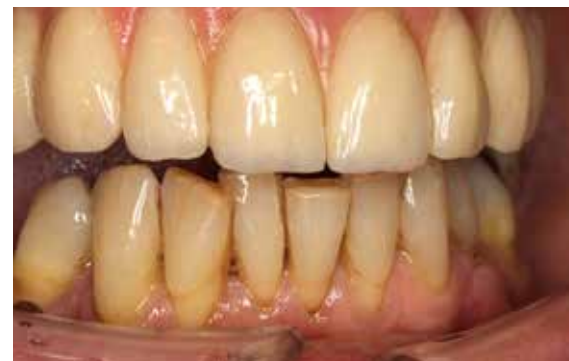

Fig. 29



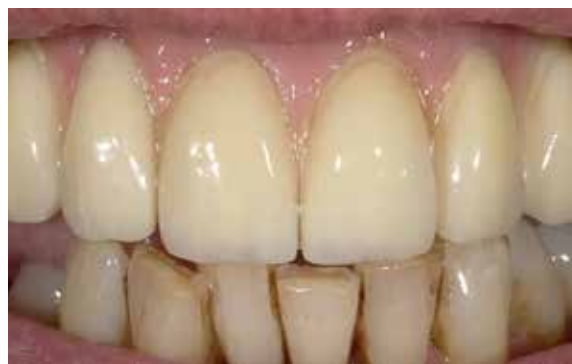

Fig. 30



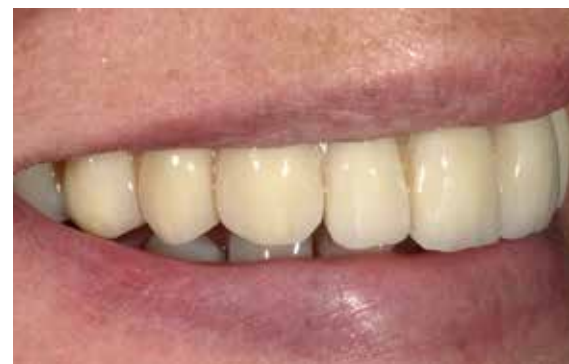

Fig. 31



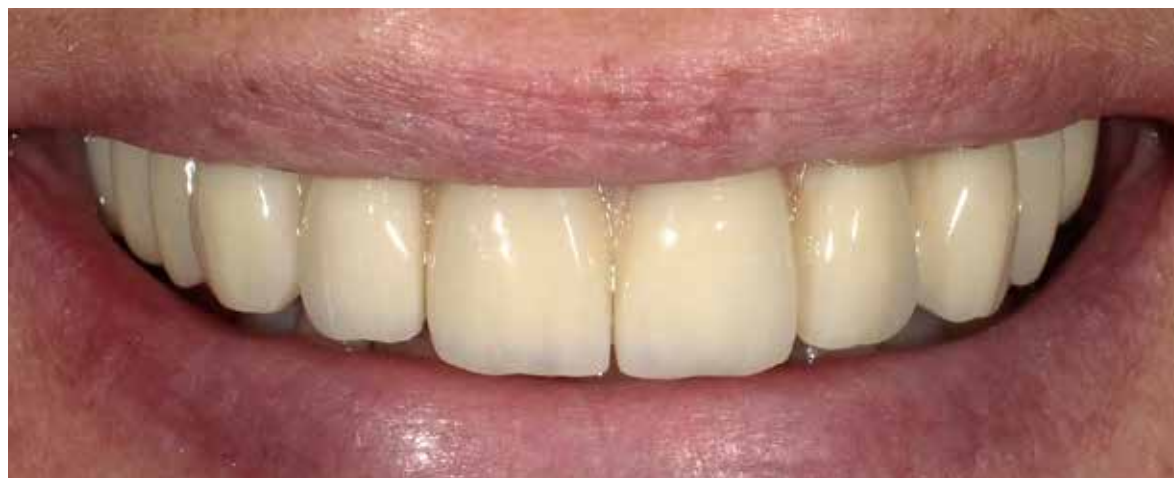

Fig. 32

RESTORATIONS WITH COMPOSITE IN CERAMIC REHABILITATION

BY FRANCISCO TROYANO, SPAIN



Francisco Troyano Aller

Technical specialist in prosthetic dentistry since 1979.

Founder of MAPIDENT, S.L. laboratory in 1987

Honorary member of ACADEN

Founding member of Dental Technological Club

Founding member of Gerber Meeting Internacional.

Courses of balanced complete prostheses since 1997.

Specialist in complete prostheses, according Dr.

Gerber's philosophy.

Courses of aesthetic prostheses and gum customization, since 2001

Lecturer in the conferences of Spanish Aesthetic Dentistry Association, October 2000.

Lecturer in the 8th Scientific Workshop of ACADEN, March, 2002 and November, 2007.

Lecturer in Mediterranean Dental Forum, January 2003.

Lecturer in Andalusian Prosthetic College (Sevilla, Granada and Jaén)

Contributor for GC in aesthetic coatings with Gradia (laboratory) and Gradia Direct Author of many scientific articles, national and international.

INTRODUCTION

For many years, many professionals, both technician and clinicians, found it stressful to deal with a case of a ceramic fracture which had been in mouth for a long period.

It is well known that when a fracture occurs in any ceramic rehabilitation in mouth, it is reckless to put the restoration back in the furnace. The most probable consequence is the crash of the ceramic, with the subsequent inconvenience of having to repair it, plus the cost.

Nowadays, these fractures can be repaired in an easy and quick way, without the high cost of doing the restoration all over again from the start.

INITIAL SITUATION

Case of a patient with a metal ceramic bridge: in a three-part bridge from 12 to 21, a fracture has occurred in piece n° 11. (Figures n° 1 and n° 2)



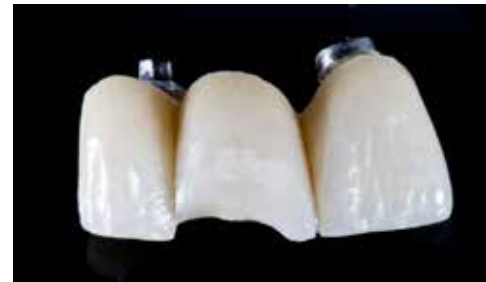

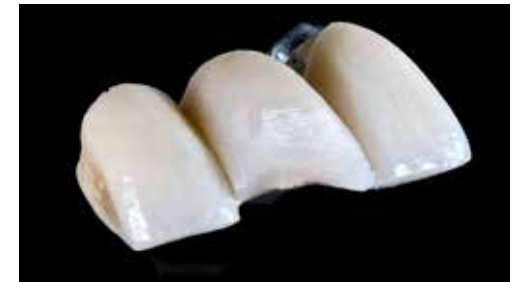

Fig. 1 & 2: Initial situation, fracture of piece 11.

PREPARATION AND BONDING

Before beginning, it is very important to get the shade, the saturation and the value of the restoration. Once we have these data, we can start with a medium grain, diamond bur, milling the surface five tenth of a millimeter on the vestibular and palatine part, scrupe the rest of the piece. Sandblast the area to be repaired, protecting the rest of the pieces of the bridge.



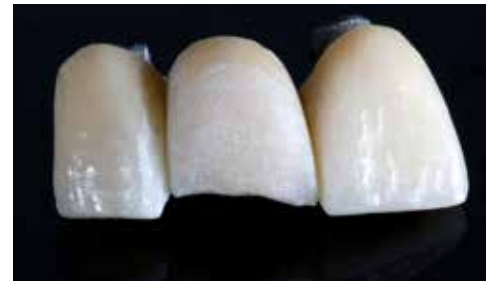

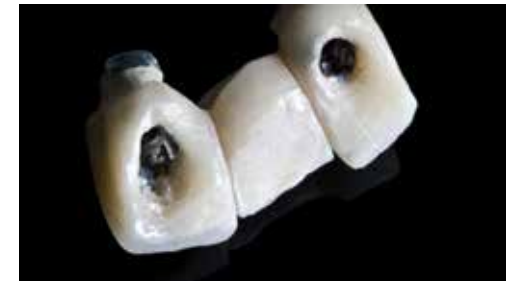

Fig. 3 & 4: Scruping and sandblasting of the surface to be repaired. Vestibular and palatine view.

Clean and dry the surface. Etch with hydrofluoric acid during two minutes and then rinse with plenty of water to remove any excess of the acid.

Then, allow the whole restoration to dry. Make sure that there are not any excess of water so the retentive surface, which we have created by scruping and etching, is not damaged.

Once the surface is clean and dry, apply the bonding agent for ceramics GC's CERAMIC PRIMER II and allow it to dry for a few minutes. There is no need for light-cure.



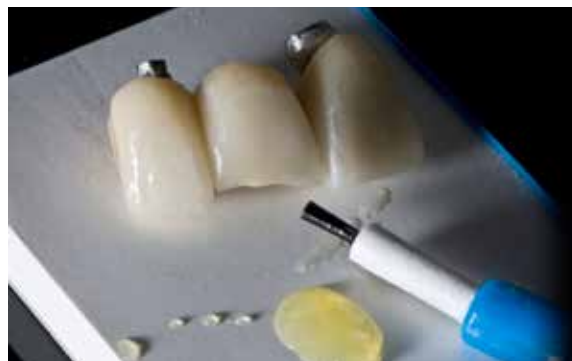

Fig. 5: Etching with hydrofluoric acid.



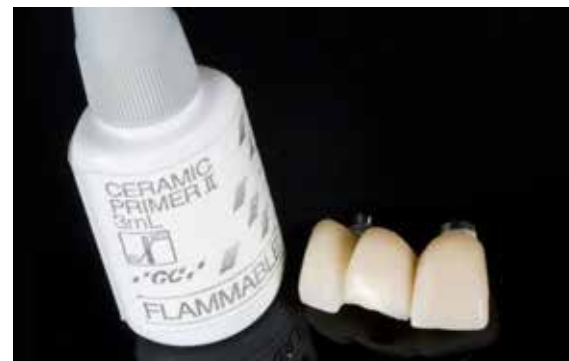

Fig. 6: Application of CERAMIC PRIMER II from GC.

LAYERING

We will use different pastes but the protocol for layering will be the same as when we do a new restoration.

We will use on the fracture opaque dentin, in this case, HB-ODA. In order to create the desired mamelon structure, it is necessary to do little incisions in incisal-cervical direction, which will ease the removing of the line of fracture line.

By applying opaque dentin the fracture line will be absorbed and thus enhances the integration within the final colour.

Apply HB-DA3 on top to continue the mamelons and overlap in wedge shape from the middle to the incisal edge.

Pre-cure for 10 seconds.



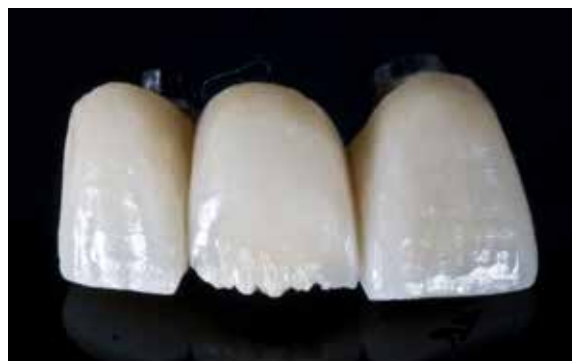

Fig. 7: Application of opaque dentin HB-ODA.



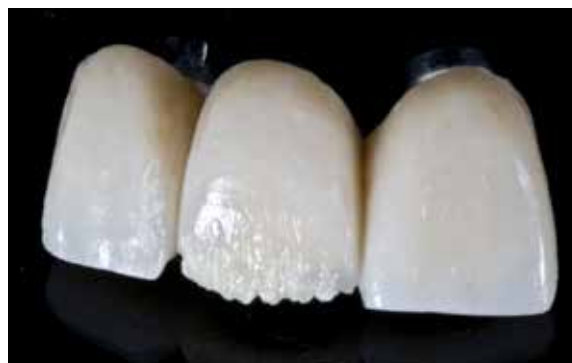

Figure 8: Dentin on its color, in this case, HB-DA3.



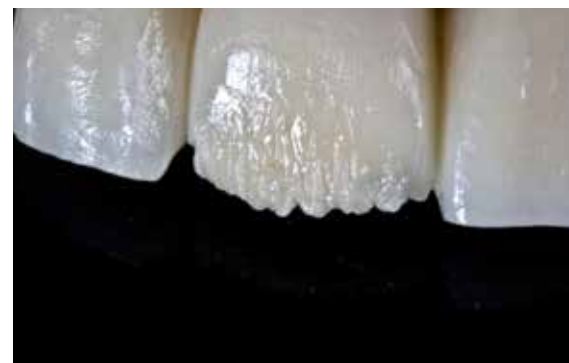

Fig. 9: Detail of the dentin. Optimal integration of color and saturation can be appreciated.

In the next step, we create the dentin-enamel junction with the paste HB-CLF, which will allow the light to scatter when it penetrates the tooth, bringing a luminosity similar to natural teeth.

Pre-cure for 10 seconds.



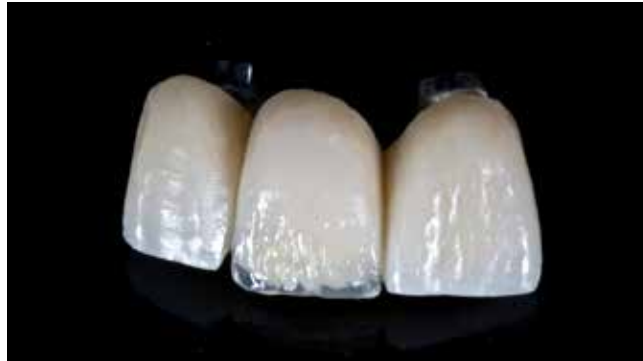

Fig. 10: Application of a thin layer of Clear Fluorescence (HB-CLF) over the entire surface.



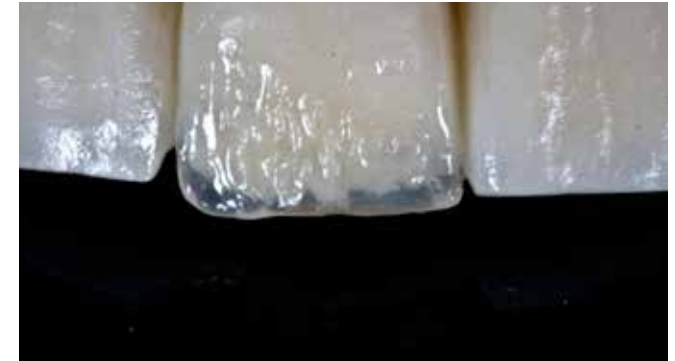

Fig. 11: Detail of the Dentin-Enamel junction, where you can see the incisal edge and its transparency.

We finish by applying enamel pastes, HB-PE, in order to create the line angles of the tooth and with HB-ED to create the vestibular and palatine part of the tooth. When modeling, MODELING LIQUID from GC will be very useful.

Pre-cure for 10 seconds.



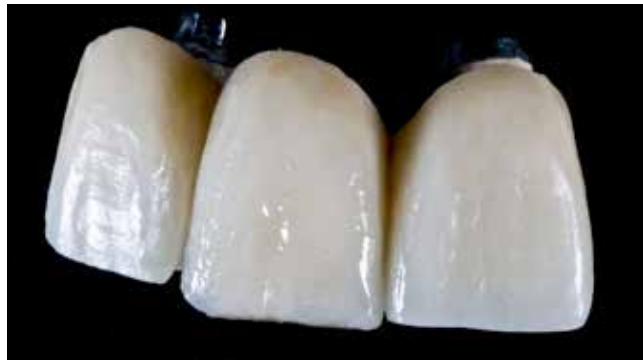

Fig. 12: Aspect of the bridge once modeling is done.



Figure 13: With Modeling Liquid, it is easier to place the different pastes and to model with a brush.

FINISH AND POLISHING

Once modeling is done, we must light-cure the restoration and remove the inhibition layer. Cover the composite crown with GC GRADIA® PLUS AIR BARRIER and light-cure with Labolight DUO for 3 minutes (Fig. n° 14 and n° 15). It is very important to cover all the restoration in order not to allow it to make contact with oxygen during the light-curing. At the end, take out of the device and rinse with cold water (do not use steam) and mill with a tungsten carbide bur at low speed.

Once you get the anatomy of the tooth, polish with GC's DIAPOLISHER PASTE, using dedicated polishing tools, finish with a mop in order to brighten it.

Final result: Restoration of a fracture in piece 22 in a metal-ceramic rehabilitation. Similar case protocol.



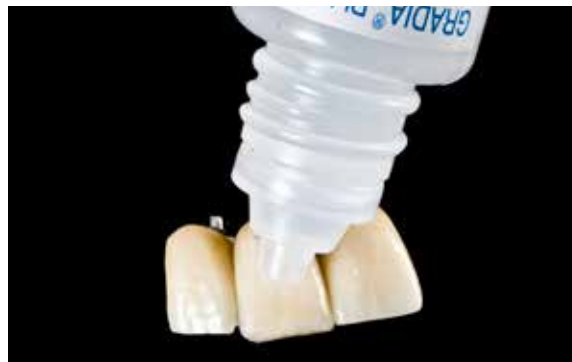

Fig. 14: Application of GC GRADIA® PLUS AIR BARRIER.



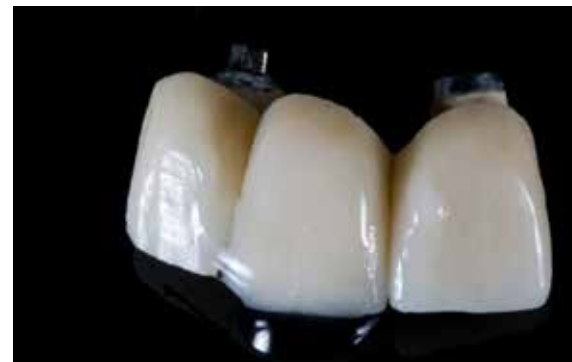

Fig. 15: Complete cover with GC GRADIA® PLUS AIR BARRIER, making sure that it has no contact with oxygen.



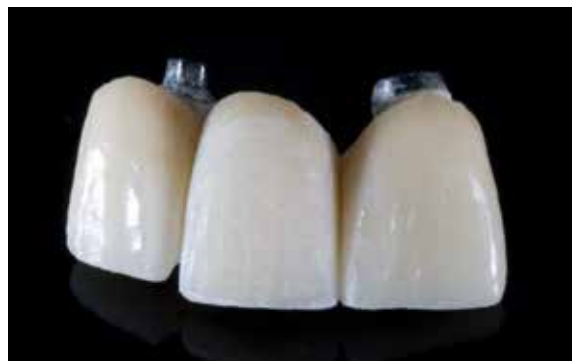

Fig. 16: Aspect of the finished restoration.



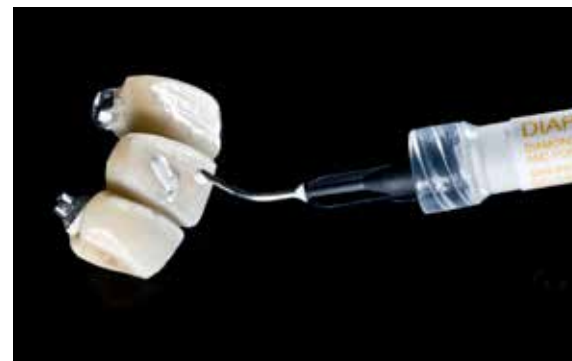

Fig. 17: Application of DIAPOLISHER PASTE.



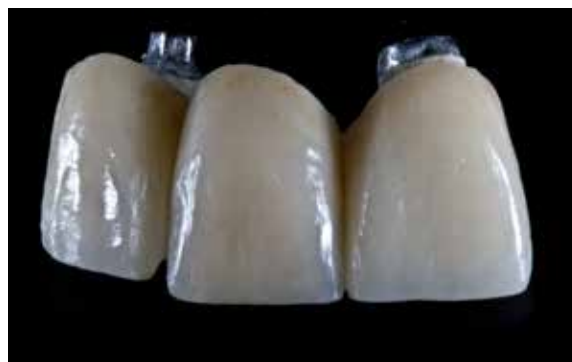

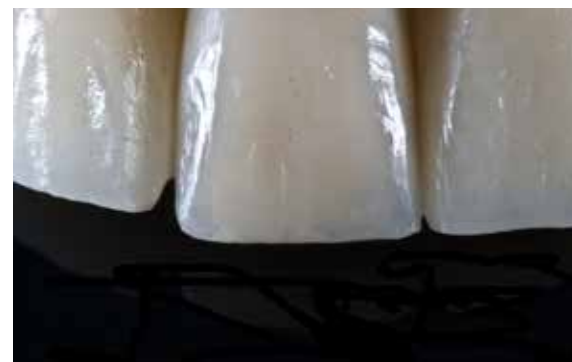

Fig. 18 & 19: Final result.



GRADIA



GRADIA

 GC EUROPE N.V.
Head Office
Researchpark
Haasrode-Leuven 1240
Interleuvenlaan 33
B-3001 Leuven
Tel. +32.16.74.10.00
Fax. +32.16.40.48.32
info@gceurope.com
http://www.gceurope.com

GC AMERICA INC.
3737 West 127th Street
USA-Alsip, ILL. 60803
Tel. +1.708.597.0900
Fax. +1.708.3771.5103
sales@gcamerica.com
www.gcamerica.com

GC SOUTH AMERICA
Rua Heliadora, 399,
Santana - São Paulo, SP,
Brasil
CEP: 02022-051
Tel. +55-11-2925-0965
CNPJ: 08.279.999/0001-61
Resp. Téc: Mayara de Santis
Ribeiro
CRO/SP 105.982

GC GERMANY GmbH
Seifgrundstraße 2
D-61348 Bad Homburg
Tel. +49.61.72.99.59.60
Fax. +49.61.72.99.59.66.6
info@germany.gceurope.com
http://germany.gceurope.com

GC ITALIA S.r.l.
Via Calabria 1
I-20098 San Giuliano Milanese
Tel. +39.02.98.28.20.68
Fax. +39.02.98.28.21.00
info@italy.gceurope.com
http://italy.gceurope.com

GC UNITED KINGDOM Ltd.
16-23, Coopers Court
Newport Pagnell
UK-Bucks. MK16 8JS
Tel. +44.1908.218.999
Fax. +44.1908.218.900
info@uk.gceurope.com
http://uk.gceurope.com

GC IBÉRICA
Dental Products, S.L.
Edificio Codesa 2
Playa de las Américas 2, 1º, Of. 4
ES-8290 Las Rozas, Madrid
Tel. +34.916.364.340
Fax. +34.916.364.341
info@spain.gceurope.com
http://spain.gceurope.com

GC AUSTRIA GmbH
Tallak 124
A-8103 Gratwein-Strassengel
Tel. +43.3124.54020
Fax. +43.3124.54020.40
info@austria.gceurope.com
http://austria.gceurope.com

GC BENELUX B.V.
Edisonbaan 12
NL-3439 MN Nieuwegein
Tel. +31.30.630.85.00
Fax. +31.30.605.59.86
info@benelux.gceurope.com
http://benelux.gceurope.com

GC EUROPE N.V.
East European Office
Siget 19B
HR-10020 Zagreb
Tel. +385.1.46.78.474
Fax. +385.1.46.78.473
info@eeo.gceurope.com
http://eeo.gceurope.com

GC FRANCE s.a.s.
8 rue Benjamin Franklin
F-94370 Sucy en Brie Cedex
Tel. +33.1.49.80.37.91
Fax. +33.1.45.76.32.68
info@france.gceurope.com
http://france.gceurope.com

GC AUSTRIA GmbH
Swiss Office
Bergstrasse 31c
CH-8890 Flums
Tel. +41.81.734.02.70
Fax. +41.81.734.02.71
info@switzerland.gceurope.com
http://switzerland.gceurope.com

GC NORDIC AB
Varuvägen 9
S-125 30 Älvsjö
Tel. +46 8 410 344 90
Fax. +46 8 555 788 05
info@nordic.gceurope.com
http://nordic.gceurope.com

GC NORDIC AB
Finnish Branch
Vanha Hommaksentie 11B
FIN-02430 Masala
Tel. & Fax. +358.9.221.82.59
info@finland.gceurope.com
http://finland.gceurope.com

GC NORDIC AB
Danish Branch
Harbour House
Sundkrogsgade 21
DK-2100 København
Tel. +45 23 26 03 82
info@denmark.gceurope.com
http://denmark.gceurope.com

GC AUSTRALASIA DENTAL PTY LTD
1753 Botany Rd
Banksmeadow
Sydney, NSW 2019
Australia
Tel. +61.2.9301.8200
Fax. +61.2.9316.4196
www.gcaustralasia.com

GC